

FRANK H. NETTER, MD

# NETTER ATLAS *of* HUMAN ANATOMY



# 8

Classic Regional Approach

EIGHTH EDITION

*with* LATIN TERMINOLOGY



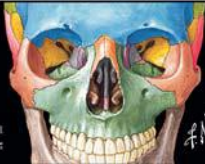

*F. Netter*  
2012

# Any screen. Any time. Anywhere.

Activate the eBook version  
of this title at no additional charge.



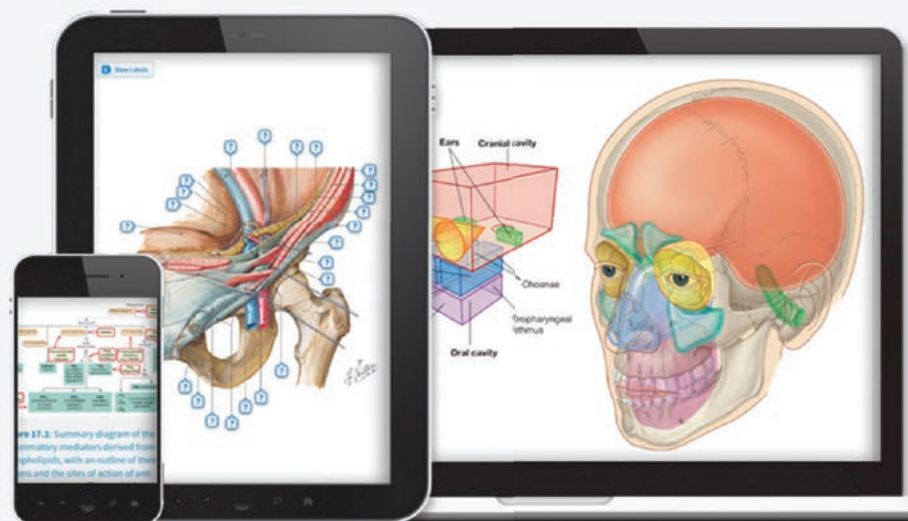

Elsevier eBooks for Medical Education gives you the power to browse and search content, view enhanced images, highlight and take notes—both online and offline.

## Unlock your eBook today.

1. Visit [studentconsult.inkling.com/redeem](http://studentconsult.inkling.com/redeem)
2. Scratch box below to reveal your code
3. Type code into “Enter Code” box
4. Click “Redeem”
5. Log in or Sign up
6. Go to “My Library”

## It's that easy!

For technical assistance:  
email [studentconsult.help@elsevier.com](mailto:studentconsult.help@elsevier.com)  
call 1-800-401-9962 (inside the US)  
call +1-314-447-8300 (outside the US)

Place Peel Off  
Sticker Here

Use of the current edition of the electronic version of this book (eBook) is subject to the terms of the nontransferable, limited license granted on [studentconsult.inkling.com](http://studentconsult.inkling.com). Access to the eBook is limited to the first individual who redeems the PIN, located on the inside cover of this book, at [studentconsult.inkling.com](http://studentconsult.inkling.com) and may not be transferred to another party by resale, lending, or other means.

EIGHTH EDITION

8

FRANK H. NETTER, MD

# NETTER ATLAS *of* HUMAN ANATOMY

Classic Regional Approach

*with* LATIN TERMINOLOGY



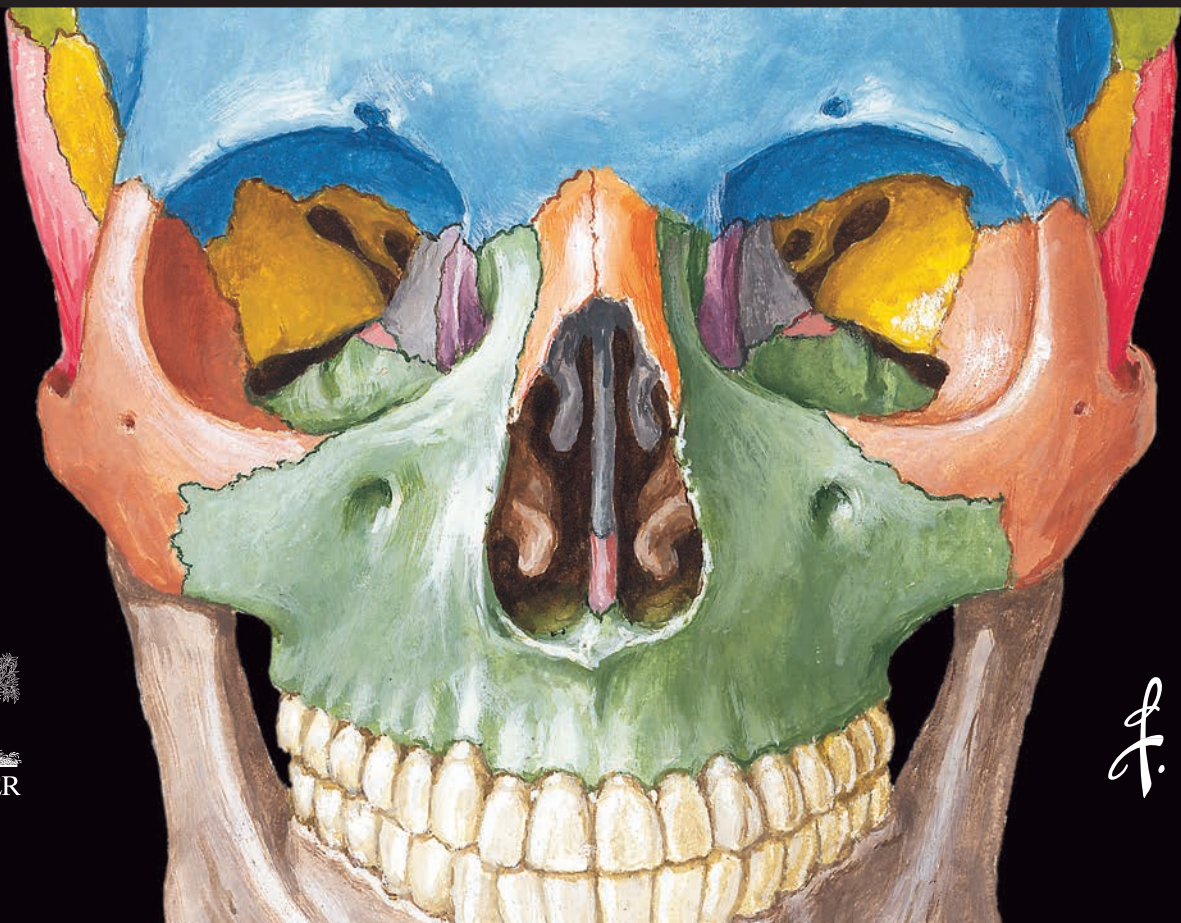

ELSEVIER  
1600 John F. Kennedy Blvd.  
Ste. 1600  
Philadelphia, PA 19103-2899

ATLAS OF HUMAN ANATOMY: CLASSIC REGIONAL APPROACH  
WITH LATIN TERMINOLOGY, EIGHTH EDITION

978-0-323-76023-2

**Copyright © 2023 by Elsevier Inc.**

Previous editions copyrighted 2019, 2014, 2011, 2006, 2003, 1997, 1989

**All rights reserved.** No part of this publication may be reproduced or transmitted in any form or by any means, electronic or mechanical, including photocopying, recording, or any information storage and retrieval system, without permission in writing from the publisher. Details on how to seek permission, further information about the Publisher's permissions policies and our arrangements with organizations such as the Copyright Clearance Center and the Copyright Licensing Agency can be found at our website: [www.elsevier.com/permissions](http://www.elsevier.com/permissions).

This book and the individual contributions contained in it are protected under copyright by the Publisher (other than as may be noted herein).

Permission to use Netter Art figures may be sought through the website [NetterImages.com](http://NetterImages.com) or by emailing Elsevier's Licensing Department at [H.Licensing@elsevier.com](mailto:H.Licensing@elsevier.com).

#### Notices

Knowledge and best practice in this field are constantly changing. As new research and experience broaden our understanding, changes in research methods, professional practices, or medical treatment may become necessary.

Practitioners and researchers must always rely on their own experience and knowledge in evaluating and using any information, methods, compounds, or experiments described herein. In using such information or methods they should be mindful of their own safety and the safety of others, including parties for whom they have a professional responsibility.

With respect to any drug or pharmaceutical products identified, readers are advised to check the most current information provided (i) on procedures featured or (ii) by the manufacturer of each product to be administered, to verify the recommended dose or formula, the method and duration of administration, and contraindications. It is the responsibility of practitioners, relying on their own experience and knowledge of their patients, to make diagnoses, to determine dosages and the best treatment for each individual patient, and to take all appropriate safety precautions.

To the fullest extent of the law, neither the Publisher nor the authors, contributors, or editors, assume any liability for any injury and/or damage to persons or property as a matter of products liability, negligence or otherwise, or from any use or operation of any methods, products, instructions, or ideas contained in the material herein.

**International Standard Book Number: 978-0-323-76023-2**

*Publisher:* Elyse O'Grady  
*Senior Content Strategist:* Marybeth Thiel  
*Publishing Services Manager:* Catherine Jackson  
*Senior Project Manager/Specialist:* Carrie Stetz  
*Book Design:* Renee Duenow

Printed in China

9 8 7 6 5 4 3 2 1



Working together  
to grow libraries in  
developing countries

[www.elsevier.com](http://www.elsevier.com) • [www.bookaid.org](http://www.bookaid.org)



# CONSULTING EDITORS

---

## *Chief Contributing Illustrator and Art Lead Editor*

**Carlos A. G. Machado, MD**

## *Terminology Content Lead Editors*

**Paul E. Neumann, MD**

Professor, Department of Medical Neuroscience  
Faculty of Medicine  
Dalhousie University  
Halifax, Nova Scotia  
Canada

**R. Shane Tubbs, MS, PA-C, PhD**

Professor of Neurosurgery, Neurology, Surgery, and  
Structural and Cellular Biology  
Director of Surgical Anatomy, Tulane University School  
of Medicine  
Program Director of Anatomical Research, Clinical  
Neuroscience Research Center, Center for Clinical  
Neurosciences  
Departments of Neurosurgery, Neurology, and Structural  
and Cellular Biology, Tulane University School  
of Medicine, New Orleans, Louisiana  
Professor, Department of Neurosurgery and Ochsner  
Neuroscience Institute, Ochsner Health System, New  
Orleans, Louisiana  
Professor of Anatomy, Department of Anatomical  
Sciences, St. George's University, Grenada  
Honorary Professor, University of Queensland, Brisbane,  
Australia  
Faculty, National Skull Base Center of California,  
Thousand Oaks, California

## *Electronic Content Lead Editors*

**Brion Benninger, MD, MBChB, MSc**

Professor of Medical Innovation, Technology, &  
Research; Professor of Clinical Anatomy  
Executive Director, Medical Anatomy Center  
Department of Medical Anatomical Sciences  
Faculty College of Dentistry  
Western University of Health Sciences  
Lebanon Oregon;  
Faculty, Sports Medicine, Orthopaedic & General Surgery  
Residencies, Samaritan Health Services, Corvallis,  
Oregon;  
Faculty, Surgery, Orthopedics & Rehabilitation, and  
Oral Maxillofacial Surgery, Oregon Health & Science  
University, Portland, Oregon;  
Visiting Professor of Medical Innovation and Clinical  
Anatomy, School of Basic Medicine, Peking Union  
Medical College, Beijing, China;  
Professor of Medical Innovation and Clinical Anatomy  
Post Graduate Diploma Surgical Anatomy, Otago  
University, Dunedin, New Zealand

**Todd M. Hoagland, PhD**

Clinical Professor of Biomedical Sciences and  
Occupational Therapy  
Marquette University College of Health Sciences  
Milwaukee, Wisconsin

## *Educational Content Lead Editors*

**Jennifer K. Brueckner-Collins, PhD**

Distinguished Teaching Professor  
Vice Chair for Educational Programs  
Department of Anatomical Sciences and Neurobiology  
University of Louisville School of Medicine  
Louisville, Kentucky

**Martha Johnson Gdowski, PhD**

Associate Professor and Associate Chair of Medical  
Education, Department of Neuroscience  
University of Rochester School of Medicine and Dentistry  
Rochester, NY

**Virginia T. Lyons, PhD**

Associate Professor of Medical Education  
Associate Dean for Preclinical Education  
Geisel School of Medicine at Dartmouth  
Hanover, New Hampshire

**Peter J. Ward, PhD**

Professor  
Department of Biomedical Sciences  
West Virginia School of Osteopathic Medicine  
Lewisburg, West Virginia

## *Emeritus Editor*

**John T. Hansen, PhD**

Professor Emeritus of Neuroscience and former Schmitt  
Chair of Neurobiology and Anatomy and Associate Dean  
for Admissions University of Rochester Medical Center  
Rochester, New York

## *Latin Lead Editor*

**Paul E. Neumann, MD**

Professor, Department of Medical Neuroscience  
Faculty of Medicine  
Dalhousie University  
Halifax, Nova Scotia  
Canada

## EDITORS OF PREVIOUS EDITIONS

---

### *First Edition*

Sharon Colacino, PhD

### *Second Edition*

Arthur F. Dalley II, PhD

### *Third Edition*

Carlos A. G. Machado, MD

John T. Hansen, PhD

### *Fourth Edition*

Carlos A. G. Machado, MD

John T. Hansen, PhD

Jennifer K. Brueckner, PhD

Stephen W. Carmichael, PhD, DSc

Thomas R. Gest, PhD

Noelle A. Granger, PhD

Anil H. Waljii, MD, PhD

### *Fifth Edition*

Carlos A. G. Machado, MD

John T. Hansen, PhD

Brion Benninger, MD, MS

Jennifer K. Brueckner, PhD

Stephen W. Carmichael, PhD, DSc

Noelle A. Granger, PhD

R. Shane Tubbs, MS, PA-C, PhD

### *Sixth Edition*

Carlos A. G. Machado, MD

John T. Hansen, PhD

Brion Benninger, MD, MS

Jennifer Brueckner-Collins, PhD

Todd M. Hoagland, PhD

R. Shane Tubbs, MS, PA-C, PhD

### *Seventh Edition*

Carlos A. G. Machado, MD

John T. Hansen, PhD

Brion Benninger, MD, MS

Jennifer Brueckner-Collins, PhD

Todd M. Hoagland, PhD

R. Shane Tubbs, MS, PA-C, PhD

## OTHER CONTRIBUTING ILLUSTRATORS

---

Rob Duckwall, MA (DragonFly Media Group)

Kristen Wienandt Marzejon, MS, MFA

Tiffany S. DaVanzo, MA, CMI

James A. Perkins, MS, MFA

# INTERNATIONAL ADVISORY BOARD

---

**Nihal Apaydin, MD, PhD**

Professor of Anatomy  
Faculty of Medicine, Department of  
Anatomy  
Ankara University;  
Chief, Department of Multidisciplinary  
Neuroscience  
Institute of Health Sciences  
Ankara, Turkey

**Hassan Amiralli, MD, MS, FUICC**

Professor and Chair  
Department of Anatomy  
American University of Antigua College  
of Medicine  
Antigua, West Indies;  
Former Professor of Surgery  
Muhimbili University of Health Sciences  
Daressalaam, Tanzania

**Belinda R. Beck, BHMS(Ed), MS, PhD**

Professor of Anatomy and Exercise  
Science  
Director, Bone Densitometry  
Griffith University, Gold Coast Campus  
Queensland, Australia

**Jonathan Campbell, MD, FAAOS**

Assistant Professor of Orthopaedic  
Surgery  
Division of Sports Medicine  
Medical College of Wisconsin  
Milwaukee, Wisconsin

**Francisco J. Caycedo, MD, FAAOS**

St. Vincent's Hospital  
Birmingham, Alabama

**Thazhumpal Chacko Mathew, MSc, PhD,  
FRCPath**

Professor  
Faculty of Allied Health Sciences  
Health Sciences Centre  
Kuwait University  
Kuwait City, Kuwait

**Eduardo Cotecchia Ribeiro, MS, PhD**

Associate Professor of Descriptive and  
Topographic Anatomy  
School of Medicine  
Federal University of São Paulo  
São Paulo, Brazil

**William E. Cullinan, PhD**

Professor and Dean  
College for Health Sciences  
Marquette University  
Milwaukee, Wisconsin

**Elisabeth Eppler, MD**

University Lecturer  
Institute of Anatomy  
University of Berne  
Berne, Switzerland

**Christopher Kelly, MD, MS**

North Carolina Heart and Vascular  
Raleigh, North Carolina

**Michelle D. Lazarus, PhD**

Director, Centre for Human Anatomy  
Education  
Monash Centre for Scholarship in Health  
Education (MCSHE) Curriculum  
Integration Network Lead  
Monash Education Academy Fellow;  
Monash University  
Clayton, Victoria, Australia

**Robert G. Louis, MD, FAANS**

Empower360 Endowed Chair for  
Skull Base and Minimally Invasive  
Neurosurgery  
Chair, Division of Neurosurgery, Pickup  
Family Neurosciences Institute  
Hoag Memorial Hospital  
Newport Beach, California

**Chao Ma, MD**

Department of Human Anatomy,  
Histology & Embryology  
Peking Union Medical College  
Beijing, China

**Diego Pineda Martínez, MD, PhD**

Chief, Department of Innovation in  
Human Biological Material  
Professor of Anatomy  
Faculty of Medicine of the National  
Autonomous University of Mexico  
President, Mexican Society of Anatomy  
Mexico City, Mexico

**William J. Swartz, PhD**

Emeritus Professor of Cell Biology and  
Anatomy  
Louisiana State University Health  
Sciences Center  
New Orleans, Louisiana

**Kimberly S. Topp, PT, PhD, FAAA**

Professor and Chair Emeritus  
Department of Physical Therapy and  
Rehabilitation Science  
School of Medicine  
University of California San Francisco  
San Francisco, California

**Ivan Varga, PhD**

Professor of Anatomy, Histology, and  
Embryology  
Faculty of Medicine  
Comenius University  
Bratislava, Slovak Republic

**Robert J. Ward, MD, CCD, DABR**

Chief Executive Officer  
Sullivan's Island Imaging, LLC  
Sullivan's Island, South Carolina;  
Professor of Radiology  
Saint Georges University  
Grenada, West Indies

**Alexandra L. Webb, BSc, MChiro, PhD**

Associate Professor  
College of Health and Medicine  
Australian National University  
Canberra, ACT, Australia

# PREFACE

The illustrations comprising the *Netter Atlas of Human Anatomy* were painted by physician-artists, Frank H. Netter, MD, and Carlos Machado, MD. Dr. Netter was a surgeon and Dr. Machado is a cardiologist. Their clinical insights and perspectives have informed their approaches to these works of art. The collective expertise of the anatomists, educators, and clinicians guiding the selection, arrangement, labeling, and creation of the illustrations ensures the accuracy, relevancy, and educational power of this outstanding collection.

You have a copy of the regionally organized 8th edition with Latin terminology. This is the traditional organization and presentation that has been used since the first edition. Also available is an English language terminology option that is also regionally organized, as well as an option with English terminology organized by body system. In all cases, the same beautiful and instructive Art Plates and Table information are included.

## New to this Edition

### New Art

More than 20 new illustrations have been added and over 30 art modifications have been made throughout this edition. Highlights include new views of the temporal and infratemporal fossa, pelvic fascia, nasal cavity and paranasal sinuses, plus multiple new perspectives of the heart, a cross-section of the foot, enhanced surface anatomy plates, and overviews of many body systems. In these pages you will find the most robust illustrated coverage to date for modern clinical anatomy courses.

### Terminology and Label Updates

This 8<sup>th</sup> edition incorporates terms of the *Terminologia Anatomica* (2nd edition), as published by the Federative International Programme on Anatomical Terminology (FIPAT) in 2019 (<https://fipat.library.dal.ca/ta2>) and adopted by the International Federation of Associations of Anatomy in 2020. A fully searchable database of the updated *Terminologia Anatomica* can be accessed at <https://ta2viewer.openanatomy.org>. Common clinical eponyms and former terminologies are selectively included, parenthetically, for clarity. In addition, a strong effort has been made to reduce label text on the page while maximizing label information through the use of abbreviations and focusing on the labels most relevant to the subject of each Plate.

### Nerve Tables

The muscle tables and clinical tables of previous editions have been so positively received that brand new tables

have been added to cover four major nerve groups: cranial nerves and the nerves of the cervical, brachial, and lumbosacral plexuses.

## Latin Nomenclature

This is the second English-Latin Netter: *Atlas of Human Anatomy*. It contains Latin anatomical terms from the second edition of *Terminologia Anatomica* (TA) (<https://FIPAT.library.dal.ca/TA2>). The revision of TA includes spelling and grammar corrections and changes recommended by FIPAT's Informatics subcommittee (*Clin Anat* 30:300-2, 2017; *Clin Anat* 33:327-31, 2020) to eliminate appositions and to adopt word order rules that simplify the terms. Every effort has been made to ensure consistency in usage of English and Latin in the plates and tables, including use of complete Latin terms, English conjunctions, and punctuation between terms.

## Latin Abbreviations

SINGULAR		PLURAL	
A., a.	Arteria, arteriae	Aa., aa.	Arteriae, arteriarum
Art., art.	Articulatio, articulationis	Artt., artt.	Articulationes, articulationum
dex.	dexter, -tra, -trum; dextri, -ae, -i	dex.	dextri, -ae, -a; dextrorum, -arum, -orum
Lig., lig.	Ligamentum, ligamenti	Ligg., ligg.	Ligamenta, ligamentorum
M., m.	Musculus, musculi	Mm., mm.	Musculi, musculorum
N., n.	Nervus, nervi	Nn., nn.	Nervi, nervorum
Proc., proc.	Processus, processus	Procc., procc.	Processus, processuum
R., r.	Ramus, rami	Rr., rr.	Rami, ramorum
sin.	sinister, -tra, -trum; sinistri, -ae, -i	sin.	sinistri, -ae, -a; sinistrorum, -arum, -orum
V., v.	Vena, venae	Vv., vv.	Venae, venarum

Each column contains the nominative and genitive forms.

## The Future of the Netter Anatomy Atlas

As the Netter Atlas continues to evolve to meet the needs of students, educators, and clinicians, we welcome suggestions! Please use the following form to provide your feedback:

<https://tinyurl.com/NetterAtlas8>





*To my dear wife, Vera*



# PREFACE TO THE FIRST EDITION

---

I have often said that my career as a medical artist for almost 50 years has been a sort of “command performance” in the sense that it has grown in response to the desires and requests of the medical profession. Over these many years, I have produced almost 4,000 illustrations, mostly for *The CIBA (now Netter) Collection of Medical Illustrations* but also for *Clinical Symposia*. These pictures have been concerned with the varied subdivisions of medical knowledge such as gross anatomy, histology, embryology, physiology, pathology, diagnostic modalities, surgical and therapeutic techniques, and clinical manifestations of a multitude of diseases. As the years went by, however, there were more and more requests from physicians and students for me to produce an atlas purely of gross anatomy. Thus, this atlas has come about, not through any inspiration on my part but rather, like most of my previous works, as a fulfillment of the desires of the medical profession.

It involved going back over all the illustrations I had made over so many years, selecting those pertinent to gross anatomy, classifying them and organizing them by system and region, adapting them to page size and space, and arranging them in logical sequence. Anatomy of course does not change, but our understanding of anatomy and its clinical significance does change, as do anatomical terminology and nomenclature. This therefore required much updating of many of the older pictures and

even revision of a number of them in order to make them more pertinent to today’s ever-expanding scope of medical and surgical practice. In addition, I found that there were gaps in the portrayal of medical knowledge as pictorialized in the illustrations I had previously done, and this necessitated my making a number of new pictures that are included in this volume.

In creating an atlas such as this, it is important to achieve a happy medium between complexity and simplification. If the pictures are too complex, they may be difficult and confusing to read; if oversimplified, they may not be adequately definitive or may even be misleading. I have therefore striven for a middle course of realism without the clutter of confusing minutiae. I hope that the students and members of the medical and allied professions will find the illustrations readily understandable, yet instructive and useful.

At one point, the publisher and I thought it might be nice to include a foreword by a truly outstanding and renowned anatomist, but there are so many in that category that we could not make a choice. We did think of men like Vesalius, Leonardo da Vinci, William Hunter, and Henry Gray, who of course are unfortunately unavailable, but I do wonder what their comments might have been about this atlas.

**Frank H. Netter, MD**  
(1906–1991)

## FRANK H. NETTER, MD

---

Frank H. Netter was born in New York City in 1906. He studied art at the Art Students League and the National Academy of Design before entering medical school at New York University, where he received his Doctor of Medicine degree in 1931. During his student years, Dr. Netter’s notebook sketches attracted the attention of the medical faculty and other physicians, allowing him to augment his income by illustrating articles and textbooks. He continued illustrating as a sideline after establishing a surgical practice in 1933, but he ultimately opted to give up his practice in favor of a full-time commitment to art. After service in the United States Army during World War II, Dr. Netter began his long collaboration with the CIBA Pharmaceutical Company (now Novartis Pharmaceuticals). This 45-year partnership resulted in the production of the extraordinary collection of medical art so familiar to physicians and other medical professionals worldwide.

Icon Learning Systems acquired the Netter Collection in July 2000 and continued to update Dr. Netter’s original paintings and to add newly commissioned paintings by artists trained in the style of Dr. Netter. In 2005, Elsevier Inc. purchased the Netter Collection and all publications from Icon Learning Systems. There are now over

50 publications featuring the art of Dr. Netter available through Elsevier Inc.

Dr. Netter’s works are among the finest examples of the use of illustration in the teaching of medical concepts. The 13-book *Netter Collection of Medical Illustrations*, which includes the greater part of the more than 20,000 paintings created by Dr. Netter, became and remains one of the most famous medical works ever published. *The Netter Atlas of Human Anatomy*, first published in 1989, presents the anatomic paintings from the Netter Collection. Now translated into 16 languages, it is the anatomy atlas of choice among medical and health professions students the world over.

The Netter illustrations are appreciated not only for their aesthetic qualities, but, more importantly, for their intellectual content. As Dr. Netter wrote in 1949 “clarification of a subject is the aim and goal of illustration. No matter how beautifully painted, how delicately and subtly rendered a subject may be, it is of little value as a *medical illustration* if it does not serve to make clear some medical point.” Dr. Netter’s planning, conception, point of view, and approach are what inform his paintings and what make them so intellectually valuable.

Frank H. Netter, MD, physician and artist, died in 1991.

# ABOUT THE EDITORS

---

**Carlos A.G. Machado, MD** was chosen by Novartis to be Dr. Netter's successor. He continues to be the main artist who contributes to the Netter collection of medical illustrations.

Self-taught in medical illustration, cardiologist Carlos Machado has contributed meticulous updates to some of Dr. Netter's original plates and has created many paintings of his own in the style of Netter as an extension of the Netter collection. Dr. Machado's photorealistic expertise and his keen insight into the physician/patient relationship inform his vivid and unforgettable visual style. His dedication to researching each topic and subject he paints places him among the premier medical illustrators at work today.

Learn more about his background and see more of his art at: <https://netterimages.com/artist-carlos-a-g-machado.html>

**Paul E. Neumann, MD** was clinically trained in anatomical pathology and neuropathology. Most of his research publications have been in mouse neurogenetics and molecular human genetics. In the past several years, he has concentrated on the anatomical sciences, and has frequently written about anatomical terminology and anatomical ontology in the journal *Clinical Anatomy*. As an officer of the Federative International Programme for Anatomical Terminology (FIPAT), he participated in the production of *Terminologia Anatomica* (2nd edition), *Terminologia Embryologica* (2nd edition), and *Terminologia Neuroanatomica*. In addition to serving as the lead Latin editor of the 8th edition of Netter's *Atlas*, he was a contributor to the 33rd edition of Dorland's *Illustrated Medical Dictionary*.

**R. Shane Tubbs, MS, PA-C, PhD** is a native of Birmingham, Alabama and a clinical anatomist. His research interests are centered around clinical/surgical problems that are identified and solved with anatomical studies. This investigative paradigm in anatomy as resulted in over 1,700 peer reviewed publications. Dr. Tubbs' laboratory has made novel discoveries in human anatomy including a new nerve to the skin of the lower eyelid, a new space of the face, a new venous sinus over the spinal cord, new connections between the parts of the sciatic nerve, new ligaments of the neck, a previously undescribed cutaneous branch of the inferior gluteal nerve, and an etiology for postoperative C5 nerve palsies. Moreover, many anatomical feasibility studies from Dr. Tubbs' laboratory have gone on to be used by surgeons from around the world and have thus resulted in new surgical/clinical procedures such as treating hydrocephalus by shunting cerebrospinal fluid into various bones, restoration of upper limb function in paralyzed patients with neurotization procedures using the contralateral spinal accessory nerve, and harvesting of clavicle for anterior cervical discectomy and fusion procedures in patients with cervical instability or degenerative spine disease.

Dr. Tubbs sits on the editorial board of over 15 anatomical journals and has reviewed for over 150 scientific journals. He has been a visiting professor to major institutions in the United States and worldwide. Dr. Tubbs

has authored over 40 books and over 75 book chapters. His published books by Elsevier include *Gray's Anatomy Review*, *Gray's Clinical Photographic Dissector of the Human Body*, *Netter's Introduction to Clinical Procedures*, and *Nerves and Nerve Injuries* volumes I and II. He is an editor for the 41st and 42nd editions of the over 150-year-old *Gray's Anatomy*, the 5th through 8th editions of *Netter's Atlas of Anatomy*, and is the editor-in-chief of the journal *Clinical Anatomy*. He is the Chair of the Federative International Programme on Anatomical Terminologies (FIPAT).

**Jennifer K. Brueckner-Collins, PhD** is a proud Kentucky native. She pursued her undergraduate and graduate training at the University of Kentucky. During her second year of graduate school there, she realized that her professional calling was not basic science research in skeletal muscle biology, but was instead was helping medical students master the anatomical sciences. She discovered this during a required teaching assistantship in medical histology, where working with students at the 10-headed microscope changed her career path.

The next semester of graduate school, she assisted in teaching dissection-based gross anatomy, although she had taken anatomy when the lab component was prosecution based. After teaching in the first lab, she knew that she needed to learn anatomy more thoroughly through dissection on her own, so she dissected one to two labs ahead of the students that semester; that was when she really learned anatomy and was inspired to teach this discipline as a profession. All of this occurred in the early 1990s when pursuing a teaching career was frowned upon by many; it was thought that you only pursued this track if you were unsuccessful in research. She taught anatomy part-time during the rest of her graduate training, on her own time, to gain requisite experience to ultimately secure a faculty position.

Dr. Brueckner-Collins spent 10 years at the University of Kentucky as a full-time faculty member teaching dissection-based gross anatomy to medical, dental and allied health students. Then, after meeting the love of her life, she moved to the University of Louisville and has taught medical and dental students there for more than a decade. Over 20 years of teaching full time at two medical schools in the state, her teaching efforts have been recognized through receipt of the highest teaching honor at each medical school in the state, the Provost's Teaching Award at University of Kentucky, and the Distinguished Teaching Professorship at University of Louisville.

**Martha Johnson Gdowski, PhD** earned her BS in Biology cum laude from Gannon University in 1990, followed by a PhD in Anatomy from the Pennsylvania State University College of Medicine in 1995. She completed postdoctoral fellowships at the Cleveland Clinic and Northwestern University School of Medicine prior to accepting a faculty position in the Department of Neuroscience at the University of Rochester School of Medicine and Dentistry in

2001. Previous research interests include the development of an adult model of hydrocephalus, sensorimotor integration in the basal ganglia, and sensorimotor integration in normal and pathological aging.

Her passion throughout her career has been in her service as an educator. Her teaching has encompassed a variety of learning formats including didactic lecture, laboratory, journal club, and problem-based learning. She has taught for four academic institutions in different capacities (The Pennsylvania State University School of Medicine, Northwestern University School of Medicine, Ithaca College, and The University of Rochester School of Medicine and Dentistry). She has taught in the following curricula: Undergraduate and Graduate Neuroscience, Graduate Neuroanatomy, Graduate Human Anatomy and Physiology for Physical Therapists, Undergraduate Medical Human Anatomy and Histology, and Undergraduate and Graduate Human Anatomy. These experiences have provided an opportunity to instruct students that vary in age, life experience, race, ethnicity and economic background, revealing how diversity in student populations enriches learning environments in ways that benefit everyone. She has been honored to be the recipient of numerous awards for her teaching and mentoring of students during their undergraduate medical education. Martha enjoys gardening, hiking, and swimming with her husband, Greg Gdowski, PhD and their dogs, Sophie and Ivy.

**Virginia T. Lyons, PhD**, is an Associate Professor of Medical Education and the Associate Dean for Preclinical Education at the Geisel School of Medicine at Dartmouth. She received her BS in Biology from Rochester Institute of Technology and her PhD in Cell Biology and Anatomy from the University of North Carolina at Chapel Hill. Dr. Lyons has devoted her career to education in the anatomical sciences, teaching gross anatomy, histology, embryology, and neuroanatomy to medical students and other health professions students. She has led courses and curricula in human gross anatomy and embryology for more than 20 years and is a strong advocate for incorporating engaged pedagogies into preclinical medical education. Dr. Lyons has been recognized with numerous awards for teaching and mentoring students, and was elected to the Dartmouth chapter of the Alpha Omega Alpha Honor Medical Society. She is the author of Netter's Essential Systems-Based Anatomy and co-author of the Human Anatomy Learning Modules website accessed by students worldwide. Dr. Lyons also serves as the Discipline Editor for Anatomy on the Aquifer Sciences Curriculum Editorial Board, working to integrate anatomical concepts into virtual patient cases that are used in multiple settings including clerkships and residency training.

**Peter J. Ward, PhD** grew up in Casper, Wyoming, graduating from Kelly Walsh High School and then attending Carnegie Mellon University in Pittsburgh, Pennsylvania. He began graduate school at Purdue University, where he first encountered gross anatomy, histology, embryology, and neuroanatomy. Having found a course of study that engrossed him, he helped teach those courses in the

veterinary and medical programs at Purdue. Dr. Ward completed a PhD program in anatomy education and, in 2005, he joined the faculty at the West Virginia School of Osteopathic Medicine (WVSOM) in Lewisburg, West Virginia. There he has taught gross anatomy, embryology, neuroscience, histology, and the history of medicine. Dr. Ward has received numerous teaching awards, including the WVSOM Golden Key Award, the Basmajian Award from the American Association of Anatomists, and has been a two-time finalist in the West Virginia Merit Foundation's Professor of the Year selection. Dr. Ward has also been director of the WVSOM plastination facility, coordinator of the anatomy graduate teaching assistants, chair of the curriculum committee, chair of the faculty council, creator and director of a clinical anatomy elective course, and host of many anatomy-centered events between WVSOM and two Japanese Colleges of Osteopathy. Dr. Ward has also served as council member and association secretary for the American Association of Clinical Anatomists. In conjunction with Bone Clones, Inc., Dr. Ward has produced tactile models that mimic the feel of anatomical structures when intact and when ruptured during the physical examination. He created the YouTube channel, Clinical Anatomy Explained! and continues to pursue interesting ways to present the anatomical sciences to the public. Dr. Ward was the Senior Associate Editor for the three volumes of *The Netter Collection: The Digestive System*, 2nd Edition, a contributor to *Gray's Anatomy*, 42nd Edition, and is author of *Netter's Integrated Musculoskeletal System: Clinical Anatomy Explained*.

**Brion Benninger, MD, MBChB, MSc** currently teaches surgical, imaging, and dynamic anatomy to medical students and residents in several countries (United States, New Zealand, China, Japan, Korea, The Caribbean, Mexico). He develops, invents, and assesses ultrasound probes, medical equipment, simulations, and software while identifying dynamic anatomy. He enjoys mixing educational techniques integrating macro imaging and surgical anatomy. Dr. Benninger developed the teaching theory of anatomy deconstruction/reconstruction and was the first to combine ultrasound with Google Glass during physical examination, coining the term "triple feedback examination." An early user of ultrasound, he continues to develop eFAST teaching and training techniques, has developed and shares a patent on a novel ultrasound finger probe, and is currently developing a new revolutionary ultrasound probe for breast screening. He is a reviewer for several ultrasound, clinical anatomy, surgical, and radiology journals and edits and writes medical textbooks. His research interests integrate clinical anatomy with conventional and emerging technologies to improve training techniques in situ and simulation. Dr. Benninger pioneered and coined the term "dynamic anatomy," developed a technique to deliver novel contrast medium to humans and was the first to reveal vessels and nerves not previously seen using CT and MRI imaging. He has mentored more than 200 students on over 350 research projects presented at national and international conferences and has received numerous awards for projects related to emergency procedures,

ultrasound, sports medicine, clinical anatomy, medical simulation, reverse translational research, medical education, and technology. He is proud to have received medical teaching awards from several countries and institutions, including being the first recipient in more than 25 years to receive the Commendation Medal Award from the Commission of Osteopathic Accreditation for innovative clinical anatomy teaching that he designed and facilitated in Lebanon, Oregon. Dr. Benninger has received sports medicine accolades from Sir Roger Bannister regarding his medical invention on shoulder proprioception. He is also Executive Director of the Medical Anatomy Center and collaborates with colleagues globally from surgical and nonsurgical specialties. He is also an invited course speaker for surgical anatomy in New Zealand. Dr. Benninger collects medical history books, loves mountains and sports, and is an anonymous restaurant critic. British mentors directly responsible for his training include Prof. Peter Bell (surgery), Prof. Sir Alec Jeffreys (genetic fingerprinting), Profs. David deBono and Tony Gershlick (cardiology), Prof. Roger Greenhalgh (vascular surgery), Profs. Chris Colton, John Webb, and Angus Wallace (orthopaedics), Prof. Harold Ellis CBE (surgery and clinical anatomy), and Prof. Susan Standing (Guys Hospital/Kings College).

**Todd M. Hoagland, PhD**, is Clinical Professor of Biomedical Sciences and Occupational Therapy at Marquette University in the College of Health Sciences. Previously he was Professor of Anatomy at the Medical College of Wisconsin (MCW). Prior to MCW, Dr. Hoagland was at Boston University School of Medicine (BUSM) and he still holds an adjunct faculty position at Boston University Goldman School of Dental Medicine. Dr. Hoagland is a

passionate teacher and is dedicated to helping students achieve their goals. He believes in being a strong steward of the anatomical sciences, which involves teaching it to students while contemporaneously developing resources to improve the transfer of knowledge and preparing the next generation to be even better teachers. While at BUSM, Dr. Hoagland was a leader for the Carnegie Initiative on the Doctorate in Neuroscience and helped develop the Vesalius Program (teacher training) for graduate students. The program ensures that graduate students learn about effective teaching, receive experiences in the classroom, and understand how to share what they learn via scholarship.

Dr. Hoagland's dedication to health professions education has been richly rewarded by numerous teaching awards from the University of Notre Dame, BUSM, and MCW. Dr. Hoagland received the Award for Outstanding Ethical Leadership in 2009, was inducted into the Alpha Omega Alpha Honor Medical Society in 2010, received the American Association of Anatomists Basmajian Award in 2012, and was inducted into the Society of Teaching Scholars in 2012 and was their director from 2016–2020.

Dr. Hoagland's scholarly activity centers on (1) evaluating content and instructional/learning methodology in Clinical Human Anatomy and Neuroanatomy courses, especially as relevant to clinical practice, (2) translating basic anatomical science research findings into clinically meaningful information, and (3) evaluating professionalism in students to enhance their self-awareness and improve patient care outcomes. Dr. Hoagland is also consulting editor for Netter's *Atlas of Human Anatomy*, co-author for the digital anatomy textbook *AnatomyOne*, and lead author for *Clinical Human Anatomy Dissection Guide*.



# ACKNOWLEDGMENTS

---

## **Carlos A. G. Machado, MD**

With the completion of this 8th edition, I celebrate 27 years contributing to the Netter brand of educational products, 25 years of which have been dedicated to the update—seven editions—of this highly prestigious, from birth, *Atlas of Human Anatomy*. For these 25 years I have had the privilege and honor of working with some of the most knowledgeable anatomists, educators, and consulting editors—my treasured friends—from whom I have learned considerably.

For the last 16 years it has also been a great privilege to be part of the Elsevier team and be under the skillful coordination and orientation of Marybeth Thiel, Elsevier's Senior Content Development Specialist, and Elyse O'Grady, Executive Content Strategist. I thank both for their friendship, support, sensibility, and very dedicated work.

Once more I thank my wife Adriana and my daughter Beatriz for all their love and encouragement, and for patiently steering me back on track when I get lost in philosophical divagations about turning scientific research into artistic inspiration—and vice-versa!

It is impossible to put in words how thankful I am to my much-loved parents, Carlos and Neide, for their importance in my education and in the formation of my moral and ethical values.

I am eternally grateful to the body donors for their inestimable contribution to the correct understanding of human anatomy; to the students, teachers, health professionals, colleagues, educational institutions, and friends who have, anonymously or not, directly or indirectly, been an enormous source of motivation and invaluable scientific references, constructive comments, and relevant suggestions.

My last thanks, but far from being the least, go to my teachers Eugênio Cavalcante, Mário Fortes, and Paulo Carneiro, for their inspiring teachings on the practical application of the knowledge of anatomy.

## **Paul E. Neumann, MD**

It has been a privilege to work on the English and Latin editions of *Netter's Atlas of Human Anatomy*. I thank the staff at Elsevier (especially Elyse O'Grady, Marybeth Thiel and Carrie Stetz), Dr. Carlos Machado, and the other editors for their efforts to produce a new, improved edition. I am also grateful to my wife, Sandra Powell, and my daughter, Eve, for their support of my academic work.

## **R. Shane Tubbs, MS, PA-C, PhD**

I thank Elyse O'Grady and Marybeth Thiel for their dedication and hard work on this edition. As always, I thank my wife, Susan, and son, Isaiah, for their patience with me on such projects. Additionally, I thank Drs. George and Frank Salter who inspired and encouraged me along my path to anatomy.

## **Jennifer K. Brueckner-Collins, PhD**

Reba McEntire once said "To succeed in life, you need three things: a wishbone, a backbone and a funny bone."

My work with the Netter Atlas and the people associated with it over the past 15 years has played an instrumental role in helping me develop and sustain these three metaphorical bones in my professional and personal life.

I am forever grateful to John Hansen who believed in my ability to serve as an editor starting with the 4th edition.

I extend my sincere thanks to Marybeth Thiel and Elyse O'Grady for not only being the finest of colleagues but part of my professional family as well. Thanks to you both for your professionalism, support, patience and collegiality.

To Carlos Machado, you continue to amaze me and inspire me with your special gift of bringing anatomy to life through your art.

For this edition, I also count in my blessings, the ability to work closely with the talented team of educational leaders, including Martha Gdowski, Virginia Lyons and Peter Ward. It is humbling to work with such brilliant and dedicated teachers as we collectively assembled the systems-based *Netter Atlas* concept.

Finally, I dedicate my work on this edition with unconditional and infinite love to Kurt, Lincoln, my Dad in Heaven, as well as my dog boys, Bingo and Biscuit.

## **Martha Johnson Gdowski, PhD**

I am grateful for the honor to work with the team of editors that Elsevier has selected for the preparation of this 8th edition; they are exceptional in their knowledge, passion as educators, and collegiality. I especially would like to thank Elyse O'Grady and Marybeth Thiel, who have been outstanding in their expertise, patience, and guidance. I am grateful to John T. Hansen, PhD, for his guidance, mentorship, and friendship as a colleague at the University of Rochester and for giving me the opportunity to participate in this work. He continues to be an outstanding role model who has shaped my career as an anatomical sciences educator. Special thanks to Carlos Machado for his gift for making challenging anatomical dissections and difficult concepts accessible to students of anatomy through his artistry, research of the details, and thoughtful discussions. I am indebted to the selfless individuals who have gifted their bodies for anatomical study, the students of anatomy, and my colleagues at the University of Rochester, all of whom motivate me to work to be the best educator I can be. I am most grateful for my loving husband and best friend, Greg, who is my greatest source of support and inspiration.

## **Virginia T. Lyons, PhD**

It has been a joy to work with members of the editorial team on the iconic *Atlas of Human Anatomy* by Frank Netter. I would like to thank Elyse O'Grady and Marybeth Thiel for their expert guidance and ability to nourish the creative process while also keeping us focused (otherwise we would have reveled in debating anatomy minutiae for hours!). I am amazed by the talent of Carlos Machado, who is able to transform our ideas into beautiful, detailed illustrations that simplify concepts for students. I appreciate the patience and support of my husband, Patrick, and



my children, Sean and Nora, who keep me sane when things get busy. Finally, I am grateful for the opportunity to teach and learn from the outstanding medical students at the Geisel School of Medicine at Dartmouth. I am fulfilled by their energy, curiosity, and love of learning.

### **Peter J. Ward, PhD**

It is a thrill and honor to contribute to the 8th edition of *Netter's Atlas of Human Anatomy*. It still amazes me that I am helping to showcase the incomparable illustrations of Frank Netter and Carlos Machado. I hope that this atlas continues to bring these works of medical art to a new generation of students as they begin investigating the awesome enigma of the human body. Thanks to all the amazing contributors and to the hardworking team at Elsevier, especially Marybeth Thiel and Elyse O'Grady, for keeping all of us moving forward. Thank you especially to Todd Hoagland for recommending me to the team. I have immense gratitude to James Walker and Kevin Hannon, who introduced me to the world of anatomy. They both seamlessly combined high expectations for their students along with enthusiastic teaching that made the topic fascinating and rewarding. Great thanks to my parents, Robert and Lucinda Ward, for their lifelong support of my education and for the many formative museum trips to stare at dinosaur bones. Sarah, Archer, and Dashiell, you are all the reason I work hard and try to make the world a slightly better place. Your love and enthusiasm mean everything to me.

### **Brion Benninger, MD, MBChB, MSc**

I thank all the healthcare institutions worldwide and the allopathic and osteopathic associations who have provided me the privilege to wake up each day and focus on how to improve our knowledge of teaching and healing the anatomy of the mind, body, and soul while nurturing humanism. I am grateful and fortunate to have my lovely wife, Alison, and thoughtful son, Jack, support my efforts during late nights and long weekends. Their laughs and experiences complete my life. I thank Elsevier, especially Marybeth Thiel, Elyse O'Grady, and Madelene Hyde for expecting the highest standards and providing guidance, enabling my fellow coeditors to work in a fluid diverse environment. Many thanks to Carlos Machado and Frank Netter; the world is proud. I thank clinicians who trained

me, especially my early gifted surgeon/anatomist/teacher mentors, Drs. Gerald Tressidor and Harold Ellis CBE (Cambridge & Guy's Hospital); Dr. S. Standring and Dr. M. Englund, who embody professionalism; Drs. P. Crone, E. Szeto, and J. Heatherington, for supporting innovative medical education; my past, current and future students and patients; and clinical colleagues from all corners of the world who keep medicine and anatomy dynamic, fresh, and wanting. Special thanks to Drs. J.L. Horn, S. Echols, J. Anderson, and J. Underwood, friends, mentors and fellow visionaries who also see "outside the box," challenging the status quo. Heartfelt tribute to my late mentors, friends, and sister, Jim McDaniel, Bill Bryan, and Gail Hendricks, who represent what is good in teaching, caring, and healing. They made this world a wee bit better. Lastly, I thank my mother for her love of education and equality and my father for his inquisitive and creative mind.

### **Todd M. Hoagland, PhD**

It is a privilege to teach clinical human anatomy, and I am eternally grateful to all the body donors and their families for enabling healthcare professionals to train in the dissection laboratory. It is my honor to work with occupational therapy and health professions students and colleagues at Marquette University. I am grateful to John Hansen and the professionals of the Elsevier team for the opportunity to be a steward of the incomparable *Netter Atlas*. Marybeth Thiel and Elyse O'Grady were especially helpful and a pleasure to work with. It was an honor to collaborate with the brilliant Carlos Machado and all the consulting editors. I thank Dave Bolender, Brian Bear, and Rebecca Lufler for being outstanding colleagues, and I thank all the graduate students I've worked with for helping me grow as a person; it is such a pleasure to see them flourish. I am deeply appreciative of Stan Hillman and Jack O'Malley for inspiring me with masterful teaching and rigorous expectations. I am indebted to Gary Kolesari and Richard Hoyt Jr for helping me become a competent clinical anatomist, and to Rob Bouchie for the intangibles and camaraderie. I am most grateful to my brother, Bill, for his unwavering optimism and for always being there. I thank my mother, Liz, for her dedication and love, and for instilling a strong work ethic. I am humbled by my three awesome children, Ella, Caleb, and Gregory, for helping me redefine love, wonder, and joy. Ola, ty moye solntse!

This page intentionally left blank

# CONTENTS

7<sup>th</sup> Edition to 8<sup>th</sup> Edition Plate Number Conversion Chart Available Online at <https://tinyurl.com/Netter7to8conversion>

## SECTION 1 INTRODUCTION • Plates 1–21

### General Anatomy • Plates 1–3

- 1 Plana Referentiae and Termini Generales
- 2 Partes Corporis Human: Anterior View of Female
- 3 Partes Corporis Human: Posterior View of Male

### Systematic Anatomy • Plates 4–21

- 4 Systema Nervosum: Overview
- 5 Dermatmata: Membra Superius and Inferius
- 6 Pars Sympathica Systematis Nervosi: Schema
- 7 Pars Parasympathica Systematis Nervosi: Schema
- 8 Systema Skeletale: Overview
- 9 Juncturae Synoviales: Types
- 10 Systema Musculare: Overview
- 11 Systema Nervosum: Segmental Motor Function
- 12 Cutis: Cross Section
- 13 Systema Cardiovasculare: Overview
- 14 Arteriae Majores: Pulse Points
- 15 Systema Cardiovasculare: Venae Systematicae Majores
- 16 Vasa Lymphatica and Organa Lymphoidea: Overview
- 17 Systema Respiratorium: Overview
- 18 Systema Digestorium: Overview
- 19 Systema Urinarium: Overview
- 20 Systemata Genitalia: Overview
- 21 Systema Endocrinum: Overview

### Electronic Bonus Plates • Plates BP 1– BP 13

- BP 1 Apparatus Pilosebaceus
- BP 2 Cavitates Majores Corporis Humani
- BP 3 Neuron and Synapsis
- BP 4 Nervus Periphericus: Typical Features
- BP 5 Sites of Visceral Referred Pain
- BP 6 Pars Sympathica Systematis Nervosi: General Topography
- BP 7 Pars Parasympathica Systematis Nervosi:  
General Topography
- BP 8 Synapses Cholinergicae and Adrenergicae: Schema
- BP 9 Os: Architecture
- BP 10 Musculus: Structure
- BP 11 Juncturae: Textus Connectivi and Cartilago Articularis
- BP 12 Systema Cardiovasculare: Composition of Blood
- BP 13 Arteria: Structure of Wall

## SECTION 2    CAPUT AND COLLUM • Plates 22–177

### Surface Anatomy • Plates 22–24

- 22      Caput and Collum: Surface Anatomy
- 23      Caput and Collum: Nervi Cutanei
- 24      Facies and Epicranium: Arteriae and Venae Superficiales

### Ossa and Juncturae • Plates 25–47

- 25      Cranium and Mandibula: Anterior View
- 26      Cranium and Mandibula: Radiographs
- 27      Cranium and Mandibula: Lateral View
- 28      Cranium and Mandibula: Lateral Radiograph
- 29      Cranium: Median Section
- 30      Calvaria
- 31      Basis Cranii: Inferior View
- 32      Basis Cranii: Superior View
- 33      Basis Cranii: Foramina and Canales (Inferior View)
- 34      Basis Cranii: Foramina and Canales (Superior View)
- 35      Cranium: Newborn
- 36      Caput and Collum: Skeleton
- 37      Skeleton Nasi and Sinus Paranasales
- 38      Cranium: Posterior and Lateral Views
- 39      Mandibula
- 40      Dentes
- 41      Dens
- 42      Articulatio Temporomandibularis
- 43      Vertebrae Cervicales: Atlas and Axis
- 44      Vertebrae Cervicales
- 45      Pars Cervicalis Columnae Vertebralis
- 46      Ligamenta Craniocervicalia Externa
- 47      Ligamenta Craniocervicalia Interna

### Collum • Plates 48–58

- 48      Musculi Superficiales Capitis: Lateral View
- 49      Musculi Colli: Anterior View
- 50      Venae Superficiales Colli
- 51      Fasciae Cervicales: Schema
- 52      Fasciae Cervicales
- 53      Musculi Infrahyoidei and Suprahyoidei
- 54      Musculi Colli: Lateral View
- 55      Musculi Colli Anteriores and Laterales
- 56      Nervi Colli
- 57      Nervi Cervicales and Plexus Cervicalis
- 58      Carotides

## Nasus • Plates 59–82

- 59 Skeleton Nasi
- 60 Facies: Musculi, Nervi, and Arteriae
- 61 Paries Lateralis Cavitatis Nasi
- 62 Paries Lateralis Cavitatis Nasalis Cranii
- 63 Paries Medialis Cavitatis Nasi: Septum Nasi
- 64 Cavitas Nasi: Nervi
- 65 Cavitas Nasi: Vasa Sanguinea
- 66 Cavitas Nasalis Cranii: Nervi (Septum Nasalis Turned Up)
- 67 Sinus Paranasales: Paramedian Views
- 68 Sinus Paranasales: Changes with Age
- 69 Sinus Paranasales: Coronal and Transverse Sections
- 70 Glandulae Salivariae
- 71 Rami Nervi Facialis and Glandula Parotidea
- 72 Musculi Masticatorii: Masseter and Musculus Temporalis
- 73 Musculi Masticatorii: Musculi Pterygoidei
- 74 Arteria Maxillaris
- 75 Fossa Temporalis and Fossa Infratemporalis
- 76 Arteria Temporalis Superficialis and Arteria Maxillaris
- 77 Nervus Mandibularis (CN V<sub>3</sub>)
- 78 Fossa Infratemporalis
- 79 Nervus Ophthalmicus and Nervus Maxillaris
- 80 Cavitas Nasi: Autonomic Innervation
- 81 Pars Media Faciei: Nervi and Arteriae
- 82 Basis Cranii: Nervi and Vasa Sanguinea

## Stoma • Plates 83–90

- 83 Cavitas Oris: Inspection
- 84 Cavitas Oris and Lingua: Afferent Innervation
- 85 Palatum: Paries Superior Cavitatis Oris
- 86 Lingua and Glandulae Salivariae: Sections
- 87 Musculi Suprahyoidei
- 88 Lingua
- 89 Dorsum Linguae
- 90 Fauces

## Pharynx • Plates 91–102

- 91 Pharynx: Nervi and Vasa Sanguinea (Posterior View)
- 92 Musculi Pharyngis: Partially Opened Posterior View
- 93 Pharynx: Opened Posterior View
- 94 Junctio Pharyngoesophagea
- 95 Pharynx: Medial View
- 96 Musculi Pharyngis: Medial View
- 97 Musculi Pharyngis: Lateral View
- 98 Stoma and Pharynx: Nervi
- 99 Caput and Collum: Arteriae



- 100 Caput and Collum: Venae
- 101 Caput and Collum: Nodi Lymphoidei
- 102 Pharynx and Lingua: Nodi Lymphoidei

### **Larynx and Glandulae Endocrinae • Plates 103–109**

- 103 Glandula Thyreoidea: Anterior View
- 104 Glandula Thyreoidea: Posterior View
- 105 Glandula Thyreoidea and Glandulae Parathyreoideae
- 106 Cartilagine Laryngis
- 107 Musculi Interni Laryngis
- 108 Larynx: Nervi and Coronal Section
- 109 Larynx: Action of Intrinsic Muscles

### **Oculus • Plates 110–120**

- 110 Palpebrae
- 111 Apparatus Lacrimalis
- 112 Musculi Externae Bulbi Oculi
- 113 Orbita: Nervi
- 114 Orbita: Superior and Anterior Views
- 115 Orbita and Palpebrae: Arteriae and Venae
- 116 Bulbus Oculi: Transverse Section
- 117 Bulbus Oculi: Camera Anterior and Camera Posterior
- 118 Lens, Fibrae Zonulares, and Corpus Ciliare
- 119 Bulbus Oculi: Vasa Sanguinea Interna
- 120 Bulbus Oculi: Vasa Sanguinea Externa

### **Auris • Plates 121–126**

- 121 Auris: Course of Sound in Cochlea
- 122 Auris Externa and Cavitas Tympani
- 123 Cavitas Tympani
- 124 Auris Interna: Labyrinthus Osseus and Labyrinthus Membranaceus
- 125 Labyrinthus Osseus and Labyrinthus Membranaceus: Schema and Section
- 126 Auris Interna: Orientation of Labyrinths in Cranium

### **Encephalon and Meninges • Plates 127–142**

- 127 Meninges and Venae Diploicae
- 128 Arteriae Meningeae
- 129 Meninges and Venae Superficiales Cerebri
- 130 Sinus Venosi Durales: Sagittal Section
- 131 Sinus Venosi Durales: Basis Cranii
- 132 Encephalon: Lateral Views
- 133 Encephalon: Medial Views
- 134 Encephalon: Inferior View
- 135 Ventriculi Encephali
- 136 Liquor Cerebrospinalis: Circulation

137	Nuclei Basales: Corpus Striatum
138	Thalamus
139	Hippocampus and Fornix
140	Truncus Encephali
141	Ventriculi and Cerebellum
142	Cerebellum

## **Nervi Craniales and Nervi Cervicales • Plates 143–162**

143	Truncus Encephali: Nuclei Nervorum Cranialium (Posterior View)
144	Truncus Encephali: Nuclei Nervorum Cranialium (Medial View)
145	Nervi Craniales: Schema of Motor and Sensory Distribution
146	Nervus Olfactorius (CN I) and Olfactory Pathways: Schema
147	Nervus Opticus (CN II) and Visual Pathway: Schema
148	Nervi Oculomotorius (CN III), Trochlearis (CN IV), and Abducens (CN VI): Schema
149	Nervus Trigeminus (CN V): Schema
150	Nervus Facialis (CN VII): Schema
151	Nervus Vestibulocochlearis (CN VIII): Schema
152	Nervus Glossopharyngeus (CN IX): Schema
153	Nervus Vagus (CN X): Schema
154	Nervus Accessorius (CN XI): Schema
155	Nervus Hypoglossus (CN XII): Schema
156	Plexus Cervicalis: Schema
157	Collum: Nervi Autonomici
158	Caput: Nervi Autonomici
159	Ganglion Ciliare: Schema
160	Ganglion Pterygopalatinum and Ganglion Submandibulare: Schema
161	Ganglion Oticum: Schema
162	Taste Pathways: Schema

## **Vasa Sanguinea Encephali • Plates 163–175**

163	Arteriae: Blood Supply to Encephalon and Meninges
164	Pars Petrosa Carotidis Internae
165	Arteriae: Schema of Blood Supply to Encephalon
166	Arteriae Encephali: Inferior Views
167	Circulus Arteriosus Cerebri (Willisii)
168	Arteriae Encephali: Frontal View and Section
169	Arteriae Encephali: Lateral and Medial Views
170	Arteriae Encephali: Rami of Arteria Vertebralis and Arteria Basilaris
171	Fossa Posterior Cranii: Venae
172	Venae Profundae Encephali
173	Venae Subependymales Encephali
174	Hypothalamus and Hypophysis
175	Hypothalamus and Hypophysis: Vasculature

## **Regional Imaging • Plates 176–177**

- 176 Cranial Imaging (MRA and MRV)
- 177 Cranial Imaging (MRI)

## **Structures with High Clinical Significance • Tables 2.1–2.5**

## **Nervi Craniales • Tables 2.6–2.8**

## **Nervi Plexus Cervicalis • Table 2.9**

## **Musculi • Tables 2.10–2.14**

## **Electronic Bonus Plates • Plates BP 14–BP 32**

- BP 14 Somatosensory System: Trunk and Limbs
- BP 15 Pyramidal System
- BP 16 3D Skull Reconstruction CTs
- BP 17 Vertebrae Cervicales: Degenerative Changes
- BP 18 Articulatio Atlantooccipitalis
- BP 19 Musculi Faciales: Anterior View
- BP 20 Musculi Faciales
- BP 21 Cavitas Nasalis Cranii: Arteriae (Septum Nasi Turned Up)
- BP 22 Nasus and Sinus Maxillaris: Transverse Section
- BP 23 Sinus Paranasales
- BP 24 Arteria Subclavia
- BP 25 Opening the Mouth: Musculus Pterygoideus Lateralis
- BP 26 Cavitas Oris and Pharynx: Afferent Innervation
- BP 27 Orbita and Bulbus Oculi: Fasciae
- BP 28 Cavitas Tympani: Medial and Lateral Views
- BP 29 Auris: Anatomy of the Pediatric Ear
- BP 30 Tuba Auditiva (Eustachii)
- BP 31 Cranial Imaging (MRV and MRA)
- BP 32 Encephalon: Axial and Coronal MRIs

## **SECTION 3 DORSUM • Plates 178–201**

## **Surface Anatomy • Plate 178**

- 178 Dorsum: Surface Anatomy

## **Columna Vertebralis • Plates 179–185**

- 179 Columna Vertebralis
- 180 Vertebrae Thoracicae
- 181 Vertebrae Lumbales
- 182 Vertebrae: Radiograph and MRI
- 183 Os Sacrum and Os Coccygis

- 184 Ligamenta Columnae Vertebralis: Lumbosacral Region
- 185 Juncturae Columnae Vertebralis: Lumbar Region

### **Medulla Spinalis • Plates 186–194**

- 186 Medulla Spinalis and Nervi Spinales
- 187 Radices Nervorum Spinalium and Vertebrae
- 188 Dermatmata
- 189 Meninges Spinales and Radices Nervorum Spinales
- 190 Nervi Spinales, Radices and Rami
- 191 Arteriae Medullae Spinalis: Schema
- 192 Arteriae Medullae Spinalis: Intrinsic Distribution
- 193 Venae Columnae Vertebralis and Venae Medullae Spinalis
- 194 Venae Columnae Vertebralis: Venae Vertebrales

### **Musculi and Nervi • Plates 195–199**

- 195 Musculi Superficiales Dorsi
- 196 Musculi Dorsi: Intermediate Layer
- 197 Musculi Profundi Dorsi
- 198 Nervi Dorsi
- 199 Nervi Dorsales Colli

### **Cross-Sectional Anatomy • Plates 200–201**

- 200 Dorsum: Cross Section of Regio Lumbalis
- 201 Nervus Spinalis Thoracicus

### **Structures with High Clinical Significance • Table 3.1**

### **Musculi • Tables 3.2–3.4**

### **Electronic Bonus Plates • Plates BP 33–BP 40**

- BP 33 Ligamenta Columnae Vertebralis
- BP 34 Pars Cervicalis Columnae Vertebralis: Radiographs
- BP 35 Pars Cervicalis Columnae Vertebralis: MRI and Radiograph
- BP 36 Pars Thoracolumbalis Columnae Vertebralis: Lateral Radiograph
- BP 37 Pars Lumbalis Columnae Vertebralis: Radiographs
- BP 38 Pars Lumbalis Columnae Vertebralis: MRIs
- BP 39 Venae Columnae Vertebralis: Detail Showing Venous Communications
- BP 40 Medulla Spinalis: Fiber Tracts in Cross Sections

## **SECTION 4 THORAX • Plates 202–266**

### **Surface Anatomy • Plate 202**

- 202 Thorax: Surface Anatomy

## **Skeleton Thoracis • Plates 203–204**

- 203 Thorax: Bony Framework
- 204 Costae and Juncturae Thoracicae

## **Glandulae Mammariae • Plates 205–208**

- 205 Glandula Mammaria
- 206 Mamma: Arteriae
- 207 Mamma: Vasa Lymphatica and Nodi Lymphoidei
- 208 Mamma: Lymphatic Drainage

## **Paries Thoracis and Diaphragma • Plates 209–216**

- 209 Paries Anterior Thoracis: Superficial Dissection
- 210 Paries Anterior Thoracis: Deeper Dissection
- 211 Paries Anterior Thoracis: Internal View
- 212 Nervi Intercostales and Arteriae Intercostales
- 213 Paries Thoracis: Venae
- 214 Nervus Phrenicus and Pericardium
- 215 Diaphragma: Facies Superior
- 216 Diaphragma: Facies Inferior

## **Pulmones, Trachea, and Bronchi • Plates 217–230**

- 217 Pulmones in Thorax: Anterior View
- 218 Pulmones in Thorax: Posterior View
- 219 Pulmones in Situ: Anterior View
- 220 Mediastinum
- 221 Pulmones: Medial Views
- 222 Arteriae Bronchiales and Venae Bronchiales
- 223 Segmenta Bronchopulmonalia: Anterior and Posterior Views
- 224 Segmenta Bronchopulmonalia: Medial and Lateral Views
- 225 Trachea and Bronchi Majores
- 226 Arbor Tracheobronchialis and Lobulus Pulmonis
- 227 Lobulus Pulmonis: Schema of Blood Circulation
- 228 Thorax: Vasa Lymphatica and Nodi Lymphoidei
- 229 Nervi Autonomici of Thorax
- 230 Arbor Tracheobronchialis: Schema of Innervation

## **Cor • Plates 231–250**

- 231 Cor in Situ
- 232 Cor: Anterior Exposure
- 233 Cor: Regiones Precordiales Auscultationis
- 234 Cor: Radiographs and CT Angiogram
- 235 Cor: Basis Cordis and Facies Diaphragmatica
- 236 Saccus Pericardiacus and Cavitas Pericardiaca
- 237 Mediastinum: Cross Section
- 238 Thorax: Coronal Section of Cor and Aorta Ascendens
- 239 Arteriae Coronariae and Venae Cardiacae



240	Arteriae Coronariae: Imaging
241	Atrium Dextrum and Ventriculus Dexter
242	Atrium Sinistrum and Ventriculus Sinister
243	Complexus Valvularis Cordis
244	Complexus Valvularis Cordis (Continued)
245	Atria, Ventriculi, and Septum Interventriculare
246	Valvae Cordis
247	Prenatal and Postnatal Circulation
248	Complexus Stimulans Cordis
249	Thorax: Nervi
250	Cor: Schema of Innervation

## **Mediastinum • Plates 251–261**

251	Mediastinum: Right Lateral View
252	Mediastinum: Left Lateral View
253	Nervus Phrenicus
254	Oesophagus in Situ
255	Oesophagus: Constrictions and Relations
256	Oesophagus: Musculi
257	Junctio Oesophagogastrica
258	Oesophagus: Arteriae
259	Oesophagus: Venae
260	Oesophagus: Vasa Lymphatica and Nodi Lymphoidei
261	Oesophagus: Nervi

## **Cross-Sectional Anatomy • Plates 262–266**

262	Thorax: Axial CT Images
263	Thorax: Cross Section at T3 Vertebral Level
264	Thorax: Cross Section at T3/T4 Disc Level
265	Thorax: Cross Section at T4/T5 Disc Level
266	Thorax: Cross Section at T7 Vertebral Level

## **Structures with High Clinical Significance • Tables 4.1–4.3**

### **Musculi • Table 4.4**

## **Electronic Bonus Plates • Plates BP 41–BP 52**

BP 41	Costae Cervicales and Related Variations
BP 42	Costae: Muscle Attachments
BP 43	Musculi Respiratorii
BP 44	Bronchiolus Terminalis and Acinus Pulmonis: Schema
BP 45	Anatomy of Ventilation and Respiration
BP 46	Arteriae Coronariae: Right Anterolateral Views with Arteriograms
BP 47	Arteriae Coronariae and Venae Cardiacae: Variations
BP 48	Oesophagus: Intrinsic Nerves and Variations
BP 49	Oesophagus: Arterial Variations

- BP 50 Thorax: Coronal Sections  
 BP 51 Thorax: Coronal CTs  
 BP 52 Vasa Sanguinea: Schema of Innervation

## SECTION 5 ABDOMEN • Plates 267–351

### Surface Anatomy • Plate 267

- 267 Abdomen: Surface Anatomy

### Paries Abdominis • Plates 268–287

- 268 Abdomen: Bony Framework  
 269 Abdomen: Regiones, Plana, and Lineae  
 270 Paries Anterior Abdominis: Superficial Dissection  
 271 Paries Anterior Abdominis: Intermediate Dissection  
 272 Paries Anterior Abdominis: Deep Dissection  
 273 Vagina Musculi Recti Abdominis: Cross Section  
 274 Paries Anterior Abdominis: Internal View  
 275 Paries Posterolateralis Abdominis  
 276 Paries Anterior Abdominis: Arteriae  
 277 Paries Anterior Abdominis: Venae  
 278 Paries Anterior Abdominis: Nervi  
 279 Nervi Intercostales  
 280 Regio Inguinalis: Dissections  
 281 Canalis Inguinalis and Funiculus Spermaticus  
 282 Vagina Femoralis and Canalis Inguinalis  
 283 Paries Posterior Abdominis: Internal View  
 284 Paries Posterior Abdominis: Arteriae  
 285 Paries Posterior Abdominis: Venae  
 286 Paries Posterior Abdominis: Vasa Lymphatica and Nodi Lymphoidei  
 287 Paries Posterior Abdominis: Nervi

### Cavitas Peritonealis • Plates 288–293

- 288 Omentum Majus and Viscera Abdominis  
 289 Mesenteria and Musculus Suspensorius Duodeni  
 290 Mesocola and Radix Mesenterii  
 291 Bursa Omentalis: Gaster Reflected  
 292 Bursa Omentalis: Cross Section  
 293 Paries Posterior Abdominis: Peritoneum

### Gaster and Intestina • Plates 294–301

- 294 Gaster in Situ  
 295 Tunica Muscosa Gastris  
 296 Duodenum in Situ  
 297 Intestinum Tenue: Tunica Mucosa and Tunica Muscularis

298	Junctio Ileocaecalis
299	Caecum and Ostium Ileale
300	Vermiform Appendix
301	Intestinum Crassum: Tunica Mucosa and Tunica Muscularis

### **Hepar, Vesica Biliaris, Pancreas, and Splen • Plates 302–307**

302	Hepar: Surfaces and Bed
303	Hepar in Situ: Trias Portae Hepatis and Tractus Portales
304	Hepar: Schema of Structure
305	Vesica Biliaris, Ductus Biliares Extrahepatici, Ductus Pancreaticus
306	Pancreas in Situ
307	Splen

### **Vasa Sanguinea Visceralia • Plates 308–318**

308	Gaster, Hepar, and Splen: Arteriae
309	Truncus Coeliacus and Rami
310	Hepar, Pancreas, Duodenum, and Splen: Arteriae
311	Celiac Arteriogram and CT Angiogram
312	Duodenum and Caput Pancreatis: Arteriae
313	Intestinum Tenue: Arteriae
314	Intestinum Crassum: Arteriae
315	Gaster, Duodenum, Pancreas, and Splen: Venae
316	Intestinum Tenue: Venae
317	Intestinum Crassum: Venae
318	Vena Portae Hepatis, Affluentes, and Anastomoses Portocavales

### **Nervi Viscerales and Plexus Viscerales • Plates 319–329**

319	Abdomen: Nervi Autonomici and Ganglia Autonomica
320	Gaster and Duodenum: Autonomic Innervation
321	Gaster and Duodenum: Autonomic Innervation (Continued)
322	Intestinum Tenue: Autonomic Innervation
323	Intestinum Crassum: Autonomic Innervation
324	Intestina: Schema of Autonomic Innervation
325	Oesophagus, Gaster, and Duodenum: Schema of Autonomic Innervation
326	Autonomic Reflex Pathways: Schema
327	Intestinum: Plexus Enterici
328	Hepar: Schema of Autonomic Innervation
329	Pancreas: Schema of Autonomic Innervation

### **Renes and Glandulae Suprarenales • Plates 330–343**

330	Renes in Situ: Anterior Views
331	Renes in Situ: Posterior Views
332	Glandulae Suprarenales
333	Ren: Gross Structure

- 334 Arteriae Intrarenales and Segmenta Renis
- 335 Ureteres in Abdomen and Pelvis
- 336 Ureteres and Vesica Urinaria: Arteriae
- 337 Fascia Renalis
- 338 Renes and Vesica Urinaria: Vasa Lymphatica and Nodi Lymphoidei
- 339 Renes, Ureteres, and Vesica Urinaria: Nervi Autonomici
- 340 Ren and Pars Abdominalis Ureteris: Schema of Autonomic Innervation
- 341 Glandulae Suprarenales: Dissection and Schema of Autonomic Innervation
- 342 Glandulae Suprarenales in Situ: Arteriae and Venae
- 343 Abdomen: Paramedian Section

### **Vasa Lymphatica and Nodi Lymphoidei • Plate 344**

- 344 Abdomen and Pelvis: Schema of Lymphatic Drainage

### **Regional Imaging • Plates 345–346**

- 345 Abdominal Scans: Axial CT Images
- 346 Abdominal Scans: Axial CT Images (Continued)

### **Cross-Sectional Anatomy • Plates 347–351**

- 347 Cross Section at T10 Vertebral Level, Through Junctio Oesophagogastrica
- 348 Cross Section at T12 Vertebral Level, Inferior to Processus Xiphoideus
- 349 Cross Section at T12/L1 Disc Level
- 350 Cross Section at L1/L2 Disc Level
- 351 Cross Section at L3/L4 Disc Level

### **Structures with High Clinical Significance • Tables 5.1–5.3**

### **Musculi • Table 5.4**

### **Electronic Bonus Plates • Plates BP 53–BP 83**

- BP 53 Regio Inguinalis and Trigonum Femorale
- BP 54 Indirect Inguinal Hernia
- BP 55 Gaster: Variations in Position and Contour in Relation to Body Habitus
- BP 56 Duodenum: Laminae
- BP 57 Appendix Vermiformis in Coronal CT image and Vesica Biliaris in MRCP
- BP 58 Hepar: Topography
- BP 59 Hepar: Variations in Form
- BP 60 Colon Sigmoideum: Variations in Position
- BP 61 Caecum: Variations in Arterial Supply and Posterior Peritoneal Attachment
- BP 62 Ductus Pancreaticus: Variations

- BP 63 Ductus Cysticus, Ductus Hepatici, and Ductus Pancreaticus: Variations
- BP 64 Arteria Cystica: Variations
- BP 65 Arteriae Hepaticae: Variations
- BP 66 Vena Portae Hepatis: Variations and Anomalies
- BP 67 Truncus Coeliacus: Variations
- BP 68 Arteriae Colicae: Variations
- BP 69 Arteriae Colicae: Variations (Continued)
- BP 70 Arteria Renalis and Vena Renalis: Variations
- BP 71 Corpusculum Renale: Histology
- BP 72 Nephron and Tubulus Colligens: Schema
- BP 73 Ren: Schema of Vasa Sanguinea Intrarenalia
- BP 74 Gaster: Vasa Lymphatica and Nodi Lymphoidei
- BP 75 Pancreas: Vasa Lymphatica and Nodi Lymphoidei
- BP 76 Intestinum Tenue: Vasa Lymphatica and Nodi Lymphoidei
- BP 77 Intestinum Crassum: Vasa Lymphatica and Nodi Lymphoidei
- BP 78 Hepar: Vasa Lymphatica and Nodi Lymphoidei
- BP 79 Abdomen: Cross Section at T12 Vertebral Level
- BP 80 Abdomen: Cross Section at L5 Vertebral Level, Near Planum Intertuberculare
- BP 81 Abdomen: Cross Section at S1 Vertebral Level, Near Spina Iliaca Anterior Superior
- BP 82 Axial CT Image of Upper Abdomen
- BP 83 Hepar and Vesica Biliaris: Variations in Arterial Blood Supply

## SECTION 6 PELVIS • Plates 352–421

### Surface Anatomy • Plate 352

- 352 Pelvis: Surface Anatomy

### Pelvis Ossea • Plates 353–357

- 353 Pelvis: Bony Framework
- 354 Radiographs of Pelvis: Male and Female
- 355 Sex Differences of Pelvis Ossea: Measurements
- 356 Ligamenta of Pelvis Ossea
- 357 Ligamenta of Os Coxae

### Diaphragma Pelvis and Organa Visceralia Pelvis • Plates 358–368

- 358 Diaphragma Pelvis: Female
- 359 Diaphragma Pelvis: Female (Medial and Superior Views)
- 360 Diaphragma Pelvis: Female (Inferior Views)
- 361 Diaphragma Pelvis: Male (Superior View)
- 362 Diaphragma Pelvis: Male (Inferior View)
- 363 Cavitas Pelvis: Female
- 364 Viscera Pelvis and Perineum: Female
- 365 Organa Genitalia Interna Feminina



- 366 Fasciae Endopelvicæ
- 367 Cavitas Pelvis: Male
- 368 Viscera Pelvis and Perineum: Male

### **Vesica Urinaria • Plates 369–371**

- 369 Vesica Urinaria: Orientation and Supports
- 370 Sphincteres Urethrae: Female
- 371 Vesica Urinaria: Female and Male

### **Organa Genitalia Feminina Interna • Plates 372–376**

- 372 Uterus, Vagina, and Supporting Structures
- 373 Uterus: Ligamenta
- 374 Uterus and Adnexa
- 375 Viscera Pelvis: Female
- 376 Ligamenta Pelvis

### **Perineum Femininum and Organa Genitalia Feminina Externa • Plates 377–380**

- 377 Perineum and Organa Genitalia Externa: Female
- 378 Perineum: Female (Superficial Dissection)
- 379 Perineum: Female (Deeper Dissection)
- 380 Spatia Perinei: Female

### **Perineum Masculinum and Organa Genitalia Masculina Externa • Plates 381–388**

- 381 Perineum and Organa Genitalia Externa: Male (Superficial Dissection)
- 382 Perineum and Organa Genitalia Externa: Male (Deeper Dissection)
- 383 Penis
- 384 Spatia Perinei: Male
- 385 Prostata and Glandula Seminalis
- 386 Urethra
- 387 Descent of Testis
- 388 Scrotum and Contents

### **Homologies of Organa Genitalia Masculina and Organa Genitalis Feminina • Plates 389–390**

- 389 Homologues of Organa Genitalia Externa
- 390 Homologues of Organa Genitalia Interna

### **Organa Genitalia Masculina Interna • Plates 391–392**

- 391 Testes
- 392 Testis, Epididymis, and Ductus Deferens

### **Rectum and Canalis Analis • Plates 393–399**

- 393 Rectum in Situ: Female and Male

394	Fossae Ischioanales
395	Rectum and Canalis Analis
396	Musculi Anorectales
397	Sphincter Externus Ani: Perineal Views
398	Spatia Perinei and Spatia Extraperitonealia Pelvis: Actual and Potential
399	Pelvic Scans: Sagittal T2-Weighted MRIs

### **Vasa Sanguinea, Vasa Lymphatica, and Nodi Lymphoidei • Plates 400–410**

400	Arteriae of Rectum and Canalis Analis: Male (Posterior View)
401	Venae of Rectum and Canalis Analis: Female (Anterior View)
402	Arteriae and Venae of Viscera Pelvis: Female (Anterior View)
403	Arteriae and Venae of Testis: Anterior View
404	Arteriae of Pelvis: Female
405	Arteriae and Venae of Pelvis: Male
406	Arteriae and Venae of Perineum and Uterus
407	Arteriae and Venae of Perineum: Male
408	Vasa Lymphatica and Nodi Lymphoidei of Pelvis and Organa Genitalia: Female
409	Nodi Inguinales and Vasa Lymphatica of Perineum: Female
410	Vasa Lymphatica and Nodi Lymphoidei of Pelvis and Organa Genitalia: Male

### **Nervi Perinei and Nervi Viscerales Pelvis • Plates 411–419**

411	Nervi of Organa Genitalia Externa: Male
412	Nervi of Viscera Pelvis: Male
413	Nervi of Perineum: Male
414	Nervi of Viscera Pelvis: Female
415	Nervi of Perineum and Organa Genitalia Externa: Female
416	Neuropathways in Parturition
417	Innervation of Organa Genitalia Feminina: Schema
418	Innervation of Organa Genitalia Masculina: Schema
419	Innervation of Vesica Urinaria and Pars Pelvica Ureteris: Schema

### **Cross-Sectional Anatomy • Plates 420–421**

420	Pelvis Masculina: Cross Section of Junctio Vesicoprostatica
421	Pelvis Feminina: Cross Section of Vagina and Urethra

### **Structures with High Clinical Significance • Tables 6.1–6.2**

#### **Musculi • Table 6.3**

### **Electronic Bonus Plates • Plates BP 84–BP 95**

BP 84	Fasciae of Pelvis and Perineum: Male and Female
BP 85	Cystourethrograms: Male and Female
BP 86	Urethra Feminina

- BP 87 Genetics of Reproduction
- BP 88 Menstrual Cycle
- BP 89 Development of Uterus
- BP 90 Ovarium, Oocyta, and Folliculi
- BP 91 Variations in Hymen
- BP 92 Cross Section of Pelvis Through Prostata
- BP 93 Arteriae and Venae of Pelvis: Male (Featuring Prostata)
- BP 94 Cross Section of Lower Pelvis
- BP 95 Endocrine Glands, Hormones, and Puberty

## SECTION 7 MEMBRUM SUPERIUS • Plates 422–490

### Surface Anatomy • Plates 422–426

- 422 Membrum Superius: Surface Anatomy
- 423 Membrum Superius: Cutaneous Innervation
- 424 Omos and Brachium: Venae Superficiales
- 425 Antebrachium and Manus: Venae Superficiales
- 426 Membrum Superius: Vasa Lymphatica and Nodi Lymphoidei

### Omos and Axilla • Plates 427–439

- 427 Humerus and Scapula
- 428 Humerus, Scapula, and Clavicula: Muscle Attachment Sites
- 429 Clavicula and Articulatio Sternoclavicularis
- 430 Omos: Anteroposterior Radiograph
- 431 Omos: Juncturae
- 432 Omos: Musculi
- 433 Axilla: Posterior Wall
- 434 Musculi Cuffiae Musculotendineae (Rotator Cuff Muscles)
- 435 Fasciae Pectoralis, Clavipectoralis, and Axillaris
- 436 Omos: Musculi and Tendines
- 437 Arteria Axillaris and Arteriae Anastomoticae Scapulae
- 438 Axilla: Anterior View
- 439 Plexus Brachialis: Schema

### Brachium • Plates 440–445

- 440 Musculi Brachii: Compartmentum Anterius
- 441 Musculi Brachii: Compartmentum Posterius
- 442 Arteria Brachialis in Situ
- 443 Membrum Superius: Arteriae
- 444 Membrum Superius: Venae
- 445 Brachium: Serial Cross Sections

### Cubitus and Antebrachium • Plates 446–461

- 446 Cubitus: Ossa
- 447 Cubitus: Radiographs

448	Cubitus: Ligamenta
449	Ossa Antebrachii
450	Musculi Antebrachii: Pronatores and Supinator
451	Musculi Antebrachii: Extensores Carpi and Digitorum
452	Musculi Antebrachii: Flexores Carpi
453	Musculi Antebrachii: Flexores Digitorum
454	Musculi Antebrachii: Pars Superficialis Compartimenti Posterioris
455	Musculi Antebrachii: Pars Profunda Compartimenti Posterioris
456	Musculi Antebrachii: Pars Superficialis Compartimenti Anterioris
457	Musculi Antebrachii: Compartimentum Anterius
458	Musculi Antebrachii: Pars Profunda Compartimenti Anterioris
459	Musculi Antebrachii: Attachments (Anterior View)
460	Musculi Antebrachii: Attachments (Posterior View)
461	Antebrachium: Serial Cross Sections

## **Carpus and Manus • Plates 462–481**

462	Ossa Carpi
463	Ossa Carpi: Movements
464	Ligamenta Carpi: Anterior View
465	Ligamenta Carpi: Posterior View
466	Ossa Manus
467	Carpus and Manus: Radiographs
468	Ligamenta Metacarpophalangea and Interphalangea
469	Carpus and Manus: Superficial Palmar Dissections
470	Carpus and Manus: Deeper Palmar Dissections
471	Manus: Musculi Lumbricales, Spatia Palmare Medium and Thenaris, Vaginae Tendinum
472	Carpus: Tendines Flexoris, Arteriae, and Nervi
473	Manus: Spatia and Vaginae Tendinum
474	Digiti: Tendines Flexoris and Extensoris
475	Musculi Manus
476	Arteriae Manus: Palmar Views
477	Carpus and Manus: Superficial Lateral Dissection
478	Carpus and Manus: Superficial Dorsal Dissection
479	Dorsum Manus and Carpus: Nervi and Arteriae
480	Carpus: Tendines Extensorum
481	Digiti

## **Nervi • Plates 482–489**

482	Carpus and Manus: Cutaneous Innervation
483	Membrum Superius: Arteriae and Nervi (Anterior View)
484	Membrum Superius: Nervi
485	Nervus Musculocutaneus
486	Nervus Medianus

- 487 Nervus Ulnaris
- 488 Nervus Radialis (in Brachium) and Nervus Axillaris
- 489 Nervus Radialis in Antebrachium and Manus

### Regional Imaging • Plate 490

- 490 Omos: MRI and CT

### Structures with High Clinical Significance • Tables 7.1–7.2

### Nervi Plexus Brachialis • Tables 7.3–7.5

### Musculi • Tables 7.6–7.8

### Electronic Bonus Plates • Plates BP 96–BP 102

- BP 96 Brachium: Arteriae
- BP 97 Antebrachium and Manus: Arteriae
- BP 98 Ligamenta Carpi: Posterior and Anterior Views
- BP 99 Flexor and Extensor Zones of Hand
- BP 100 Cross Sections Through Ossa Metacarpi and Carpi
- BP 101 Cross Section of Manus: Axial View
- BP 102 Cross Section of Manus: Axial View (Continued)

## SECTION 8 MEMBRUM INFERIUS • Plates 491–556

### Surface Anatomy • Plates 491–494

- 491 Membrum Inferius: Surface Anatomy
- 492 Vena Superficiales Membri Inferioris: Anterior View
- 493 Vena Superficiales Membri Inferioris: Posterior View
- 494 Membrum Inferius: Vasa Lymphatica and Nodi Lymphoidei

### Coxa, Natis, and Femur • Plates 495–515

- 495 Os Coxae
- 496 Articulatio Coxae
- 497 Articulatio Coxae: Anteroposterior Radiograph
- 498 Musculi Glutei and Musculi Femoris: Attachments (Anterior View)
- 499 Musculi Glutei and Musculi Femoris: Attachments (Posterior View)
- 500 Os Femoris
- 501 Musculi Glutei and Musculi Femoris: Lateral View
- 502 Musculi Femoris: Compartmentum Anterius
- 503 Musculi Femoris: Compartmentum Mediale
- 504 Musculi Glutei and Musculi Femoris: Posterior Views
- 505 Psoas and Musculus Iliacus
- 506 Plexus Lumbosacralis



507	Plexus Lumbalis
508	Plexus Sacralis and Plexus Coccygeus
509	Arteriae Femoris: Anterior Views
510	Arteriae Femoris: Anterior View of Deeper Dissection
511	Arteriae Femoris: Posterior View
512	Nervi Glutei
513	Bursae Coxae: Posterior and Anterolateral Views
514	Caput and Collum Ossis Femoris: Arteriae
515	Femur: Serial Cross Sections

## **Genu** • Plates 516–523

516	Genu: Medial and Lateral Views
517	Genu: Anterior Views
518	Genu: Interior Views
519	Genu: Ligamenta Cruciata and Collateralia
520	Genu: Anteroposterior Radiograph and Posterior View
521	Genu: Posterior and Sagittal Views
522	Arteriae Membri Inferioris
523	Venae Membri Inferioris

## **Crus** • Plates 524–534

524	Tibia and Fibula: Anterior and Posterior Views
525	Tibia and Fibula: Additional Views and Cross Section
526	Musculi Cruris: Attachments
527	Musculi Cruris: Pars Superficialis Compartimenti Posterioris
528	Musculi Cruris: Pars Superficialis Compartimenti Posterioris (Partial Dissection)
529	Musculi Cruris: Pars Profunda Compartimenti Posterioris
530	Musculi Cruris: Compartmentum Laterale
531	Musculi Cruris: Compartmentum Anterius
532	Musculi Cruris: Compartmentum Anterius (Partial Dissection)
533	Venae Cruris
534	Crus: Cross Sections and Compartimenta

## **Talus and Pes** • Plates 535–549

535	Ossa Pedis: Superior and Inferior Views
536	Ossa Pedis: Lateral and Medial Views
537	Calcaneus
538	Ligamenta Tali and Pedis
539	Ligamenta Pedis: Plantar View
540	Vaginae Tendinum Tali
541	Musculi Dorsales Pedis: Superficial Dissection
542	Musculi Dorsales Pedis: Deep Dissection
543	Planta: Superficial Dissection
544	Musculi Plantares Pedis: First Layer
545	Musculi Plantares Pedis: Second Layer
546	Musculi Plantares Pedis: Third Layer

547	Musculi Interossei and Arteriae Profundae Pedis
548	Musculi Interossei Pedis
549	Pes: Cross Section

## **Nervi • Plates 550–554**

550	Nervus Femoralis and Nervus Cutaneus Lateralis Femoris
551	Nervus Obturatorius
552	Nervus Ischiadicus and Nervus Cutaneus Posterior Femoris
553	Nervus Tibialis
554	Nervus Fibularis Communis

## **Regional Imaging • Plates 555–556**

555	Coxa: MRI and 3D CT
556	Talus: Radiographs

## **Structures with High Clinical Significance • Tables 8.1–8.2**

## **Nervi Plexus Lumbosacralis • Tables 8.3–8.5**

## **Musculi • Tables 8.6–8.9**

## **Electronic Bonus Plates • Plates BP 103–BP 112**

BP 103	Genu and Pes: Arteriae
BP 104	Coxa: Cross-Sectional Anatomy
BP 105	Femur and Genu: Arteriae
BP 106	Crus: Serial Cross Sections
BP 107	Genu: Osteology
BP 108	Genu: Lateral View Radiograph
BP 109	Pes: Nervi and Arteriae
BP 110	Talus and Pes: Cross-Sectional Anatomy
BP 111	Pes: Cross-Sectional Anatomy
BP 112	Unguis Digiti Pedis: Anatomy

## **References**

## **Index**

# INTRODUCTION

1

**General Anatomy**  
**Systematic Anatomy**

1–3  
4–21

**Electronic Bonus Plates**

BP 1– BP 13

## ELECTRONIC BONUS PLATES

---



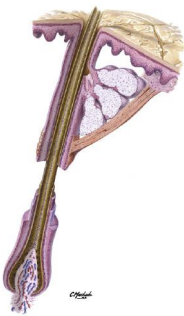

**BP 1** Apparatus Pilosebaceus



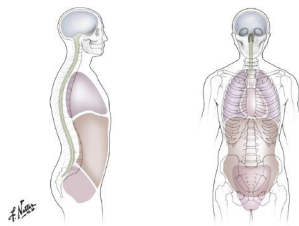

**BP 2** Cavitates Majores  
Corporis Humani



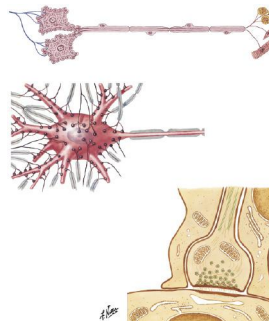

**BP 3** Neuron and Synapsis



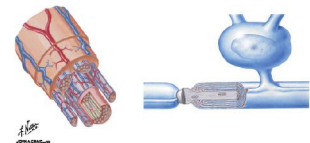

**BP 4** Nervus Periphericus:  
Typical Features



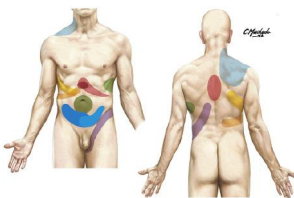

**BP 5** Sites of Visceral  
Referred Pain



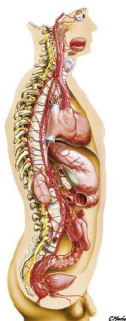

**BP 6** Divisio Sympathica:  
General Topography



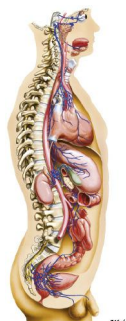

**BP 7** Divisio Parasympathica:  
General Topography

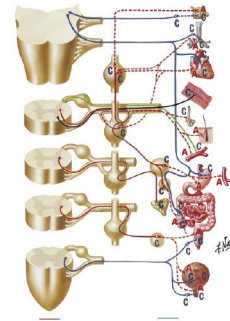

**BP 8** Synapses Cholinergicae  
and Adrenergicae: Schema

**ELECTRONIC BONUS PLATES**—*cont'd*

---

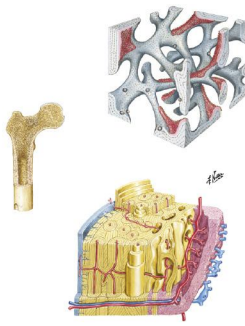

**BP 9 Os: Architecture**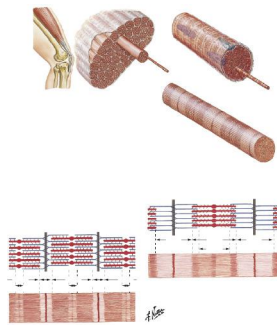 **BP 10 Musculus: Structure**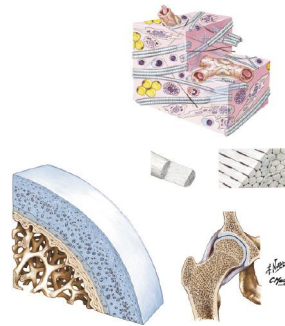 **BP 11 Juncturae: Textus  
Connectivi and Cartilago  
Articularis**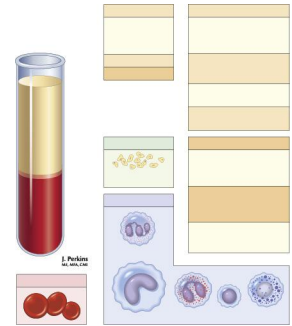 **BP 12 Systema  
Cardiovasculare:  
Composition of Blood**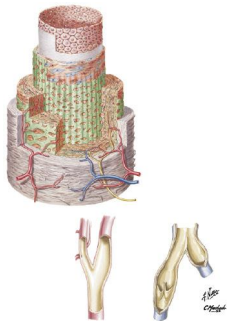 **BP 13 Arteria: Structure of  
Wall**



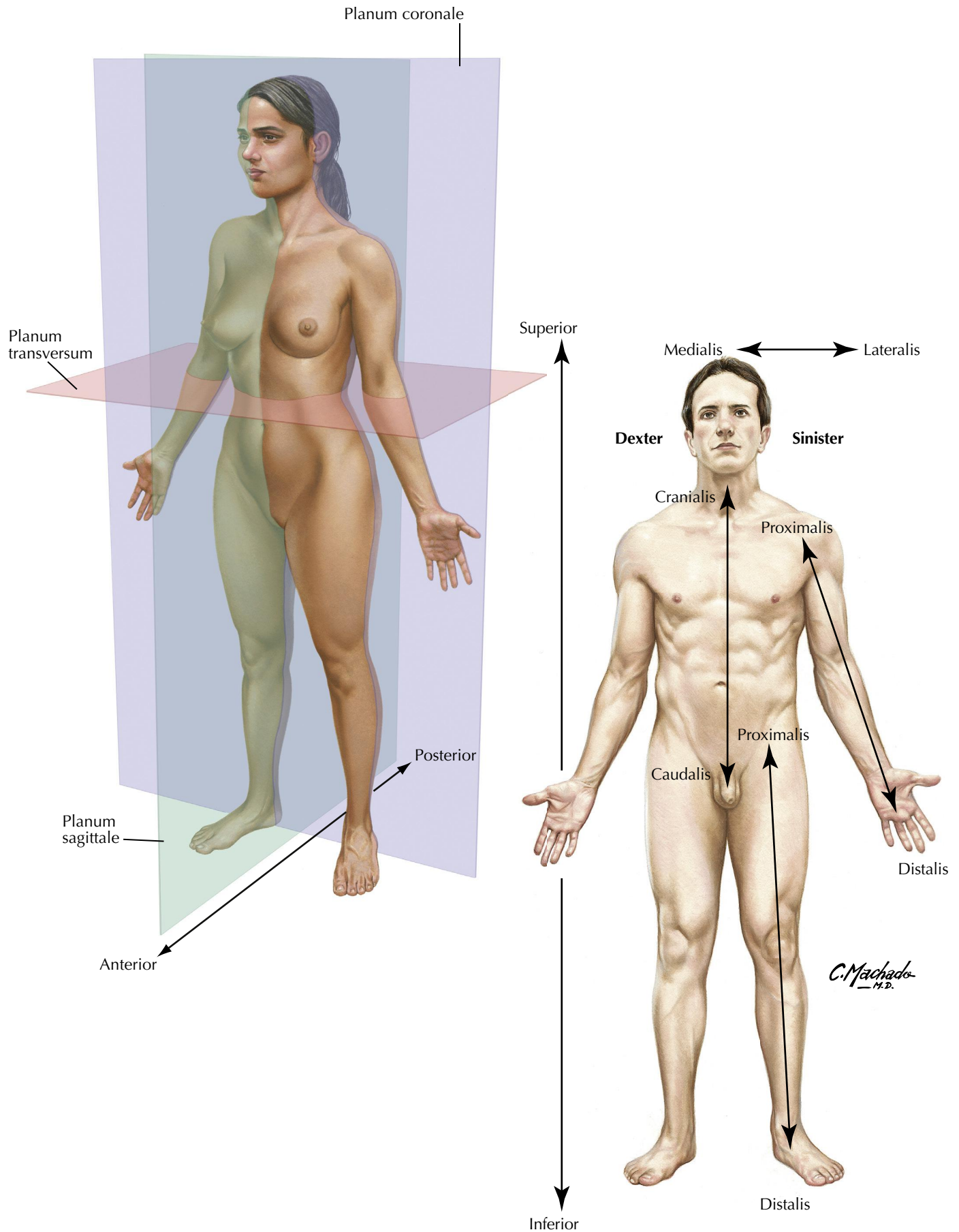

# Partes Corporis Human: Anterior View of Female

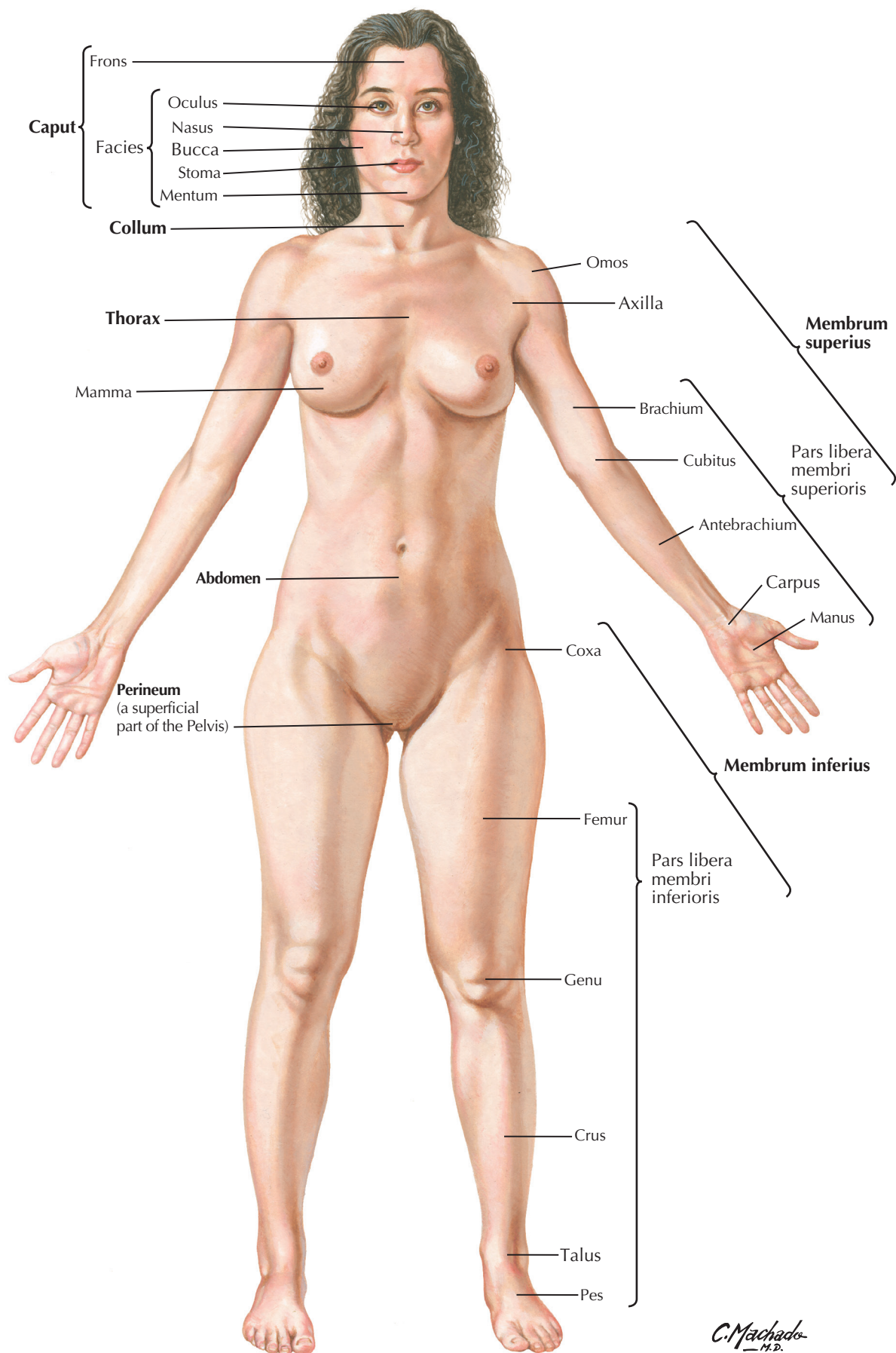

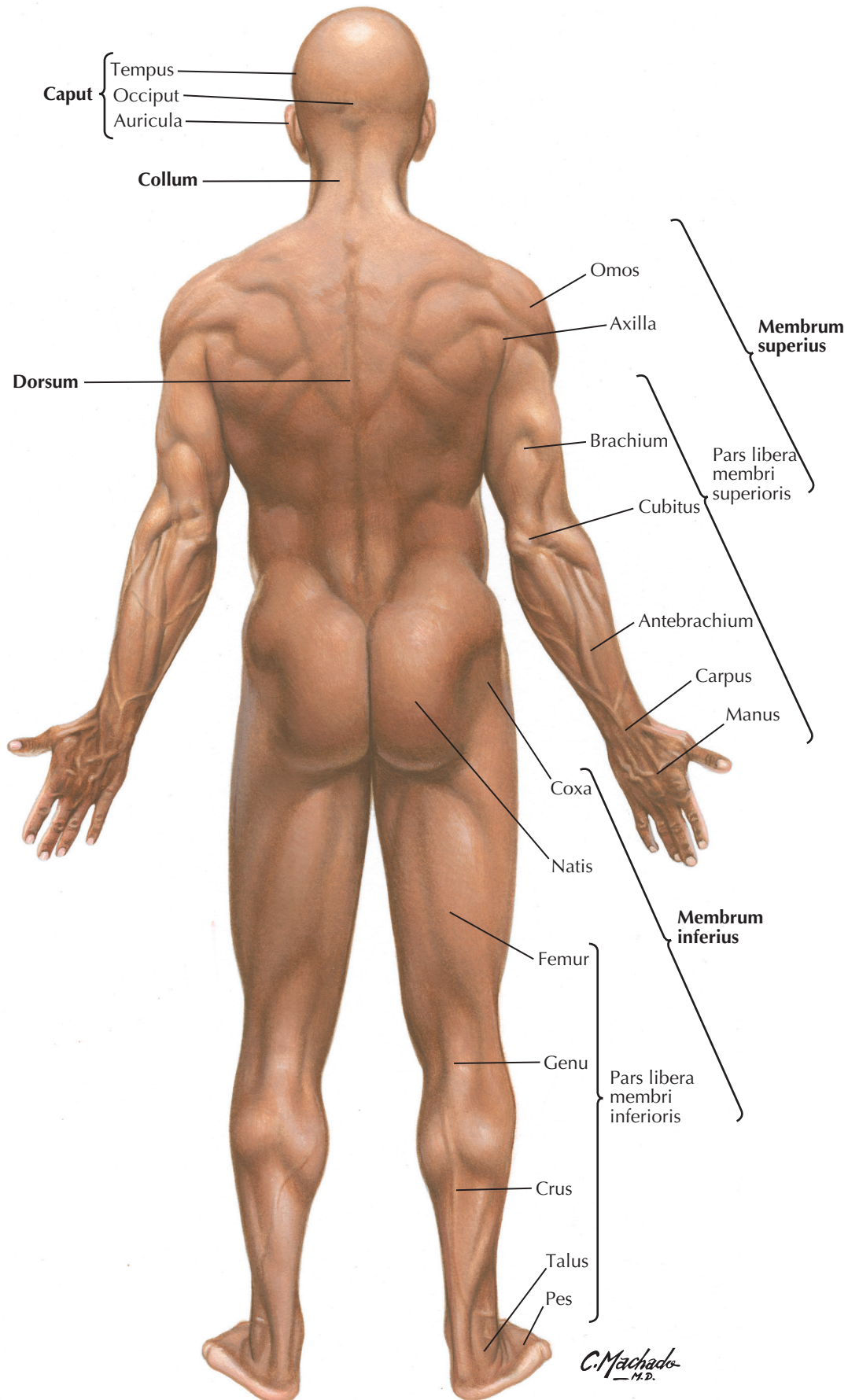

# Systema Nervosum: Overview





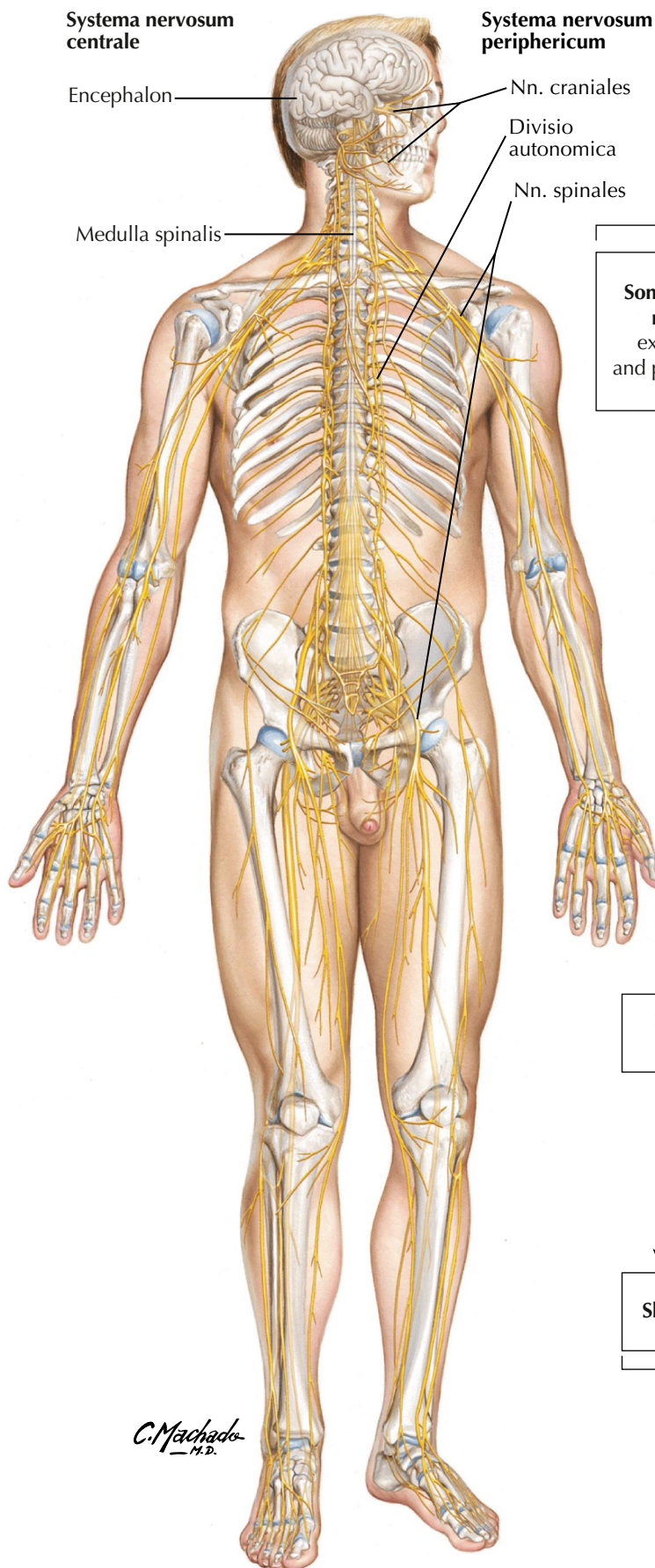

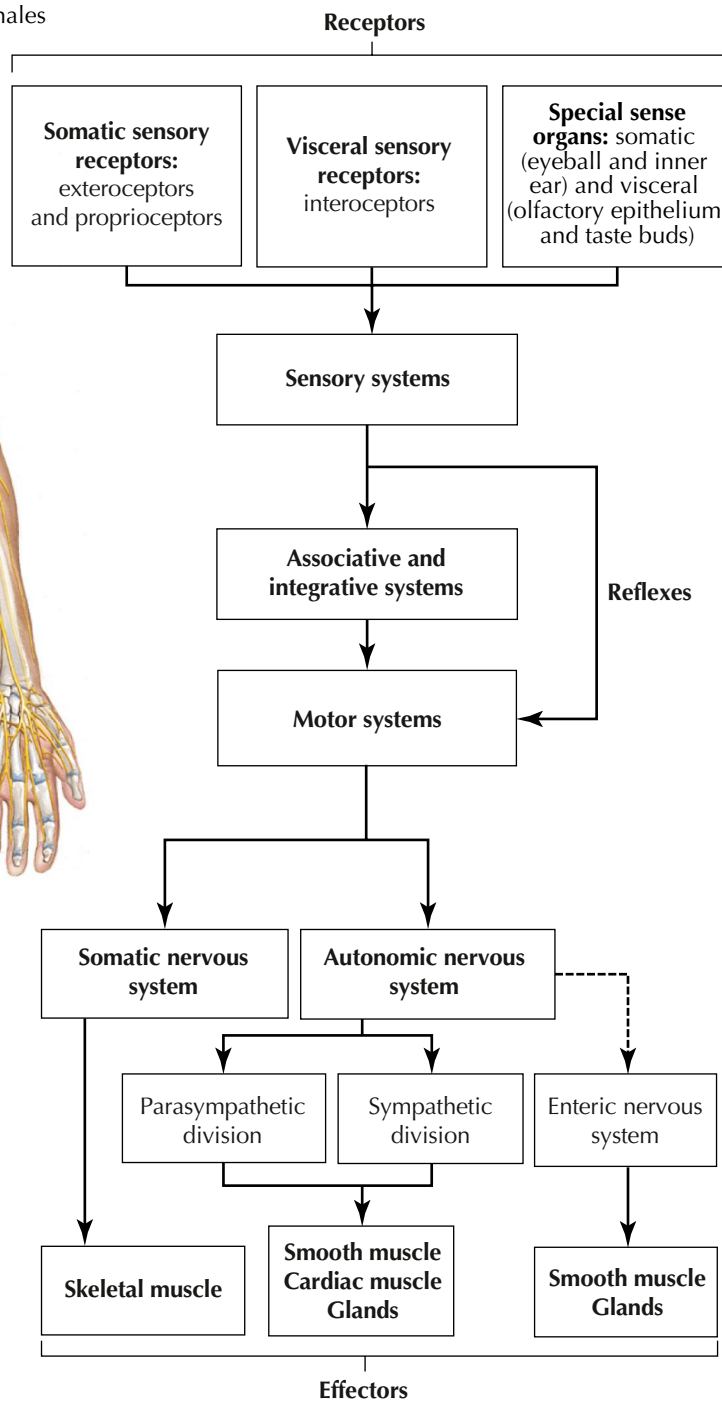

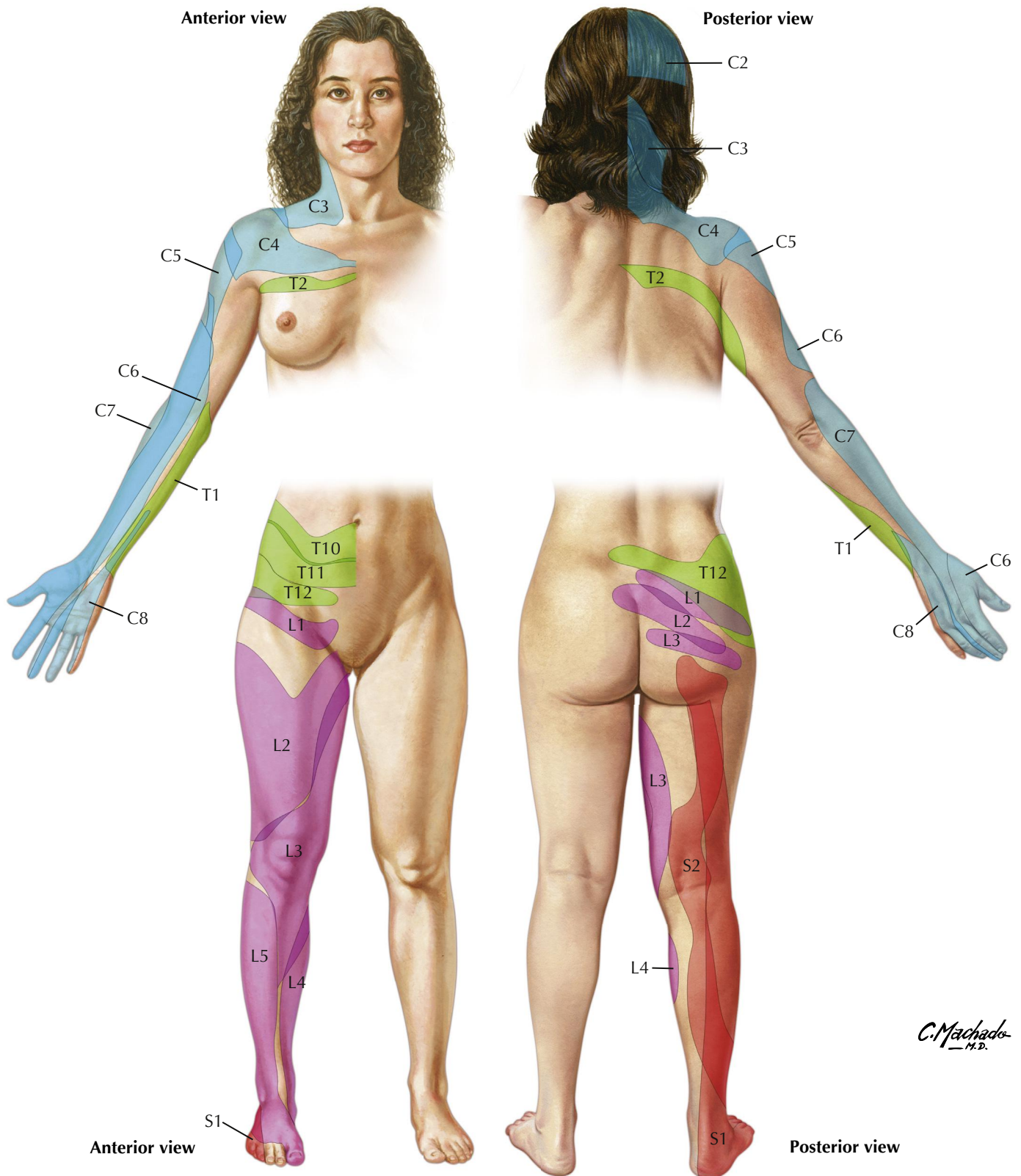

*C. Machado*  
M.D.

Schematic based on Lee MW, McPhee RW, Stringer MD. An evidence-based approach to human dermatomes. *Clin Anat.* 2008 Jul;21(5):363-73. doi: 10.1002/ca.20636. PMID: 18470936. Please note that these areas are not absolute and vary from person to person. S3, S4, S5, Co supply the perineum but are not shown for reasons of clarity. Of note, the dermatomes are larger than illustrated as the figure is based on best evidence; gaps represent areas in which the data are inconclusive.

# Pars Sympathica Systematis Nervosi: Schema

See also Plates 229, 249, 341, BP 6, BP 8, BP 52

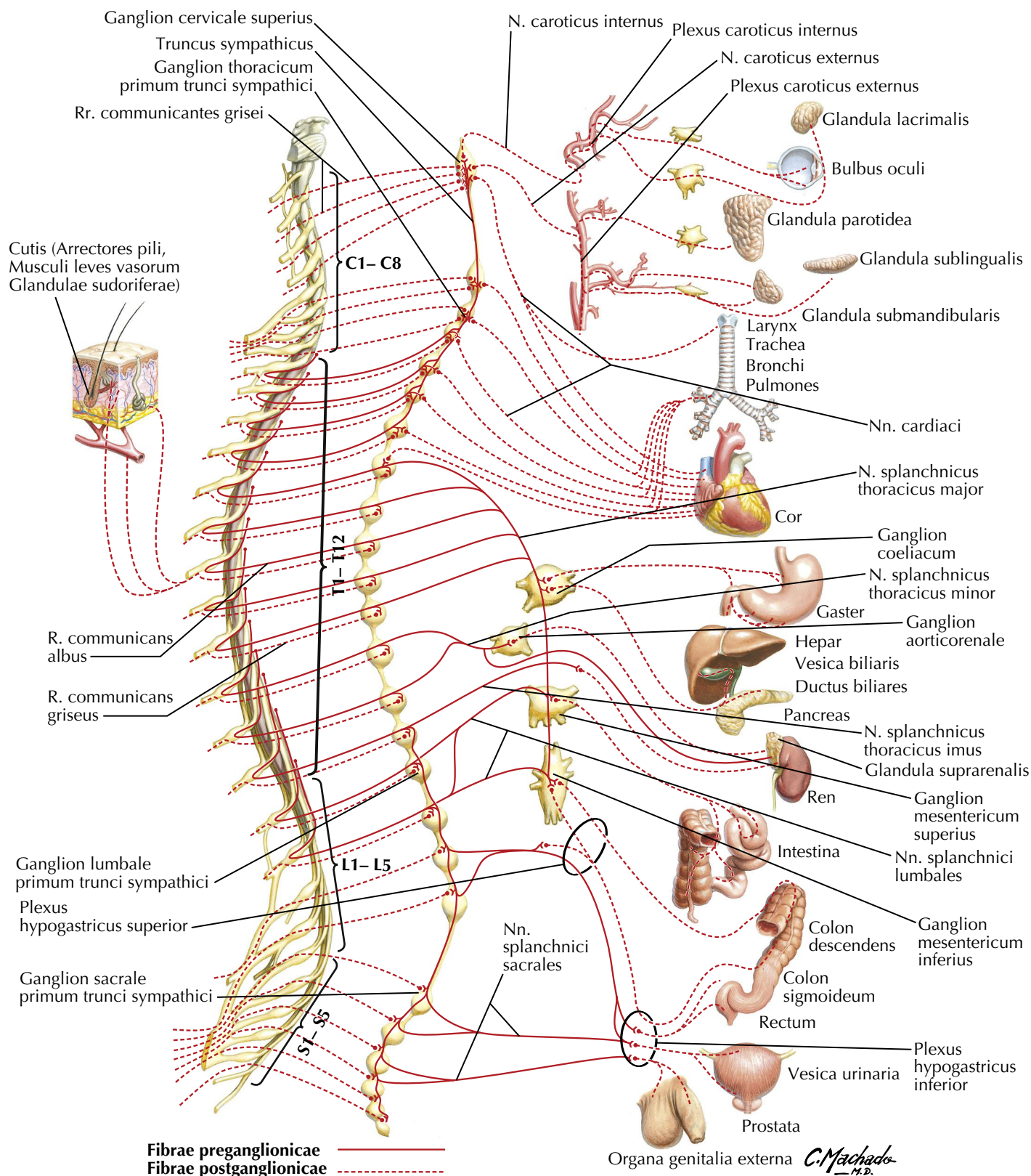

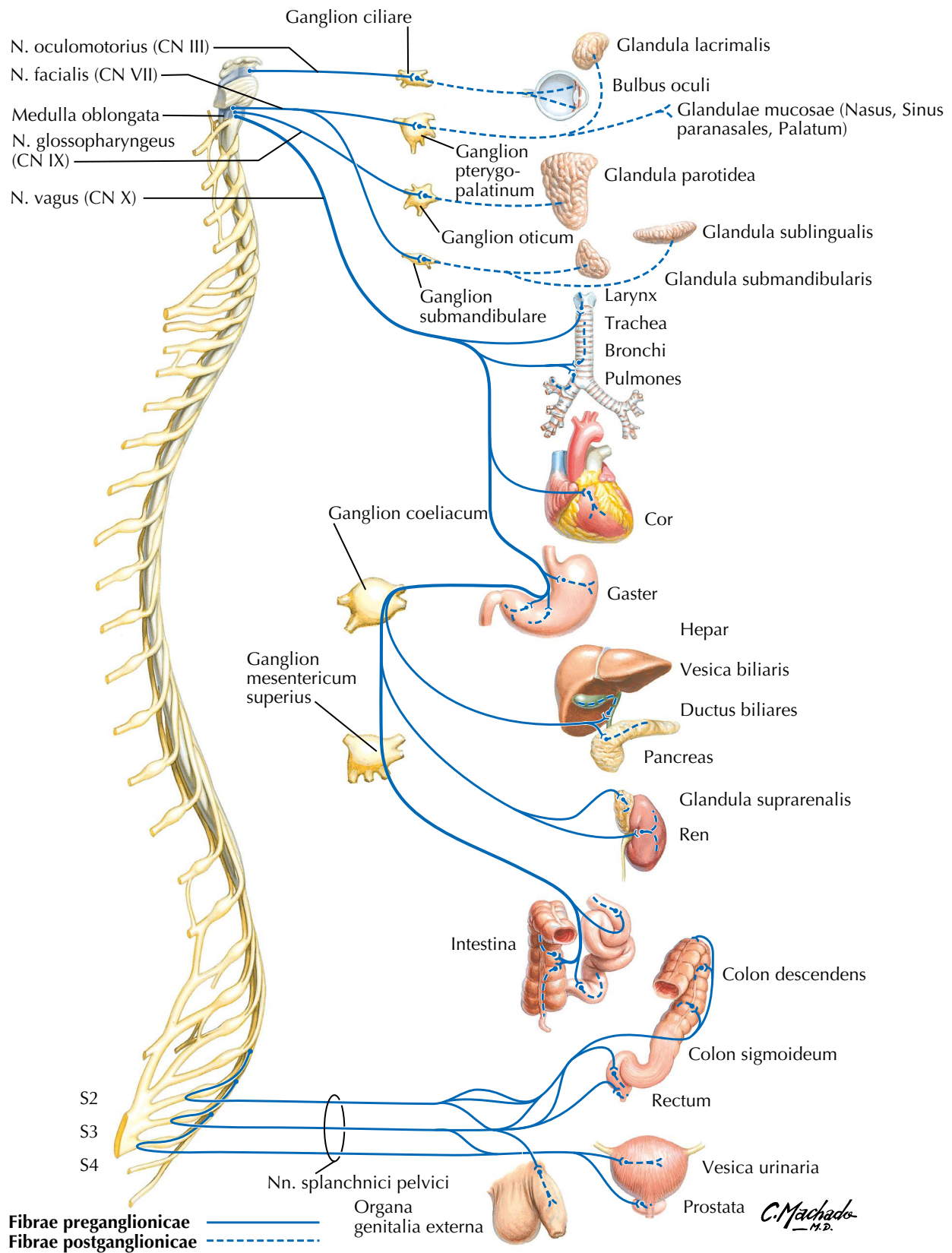

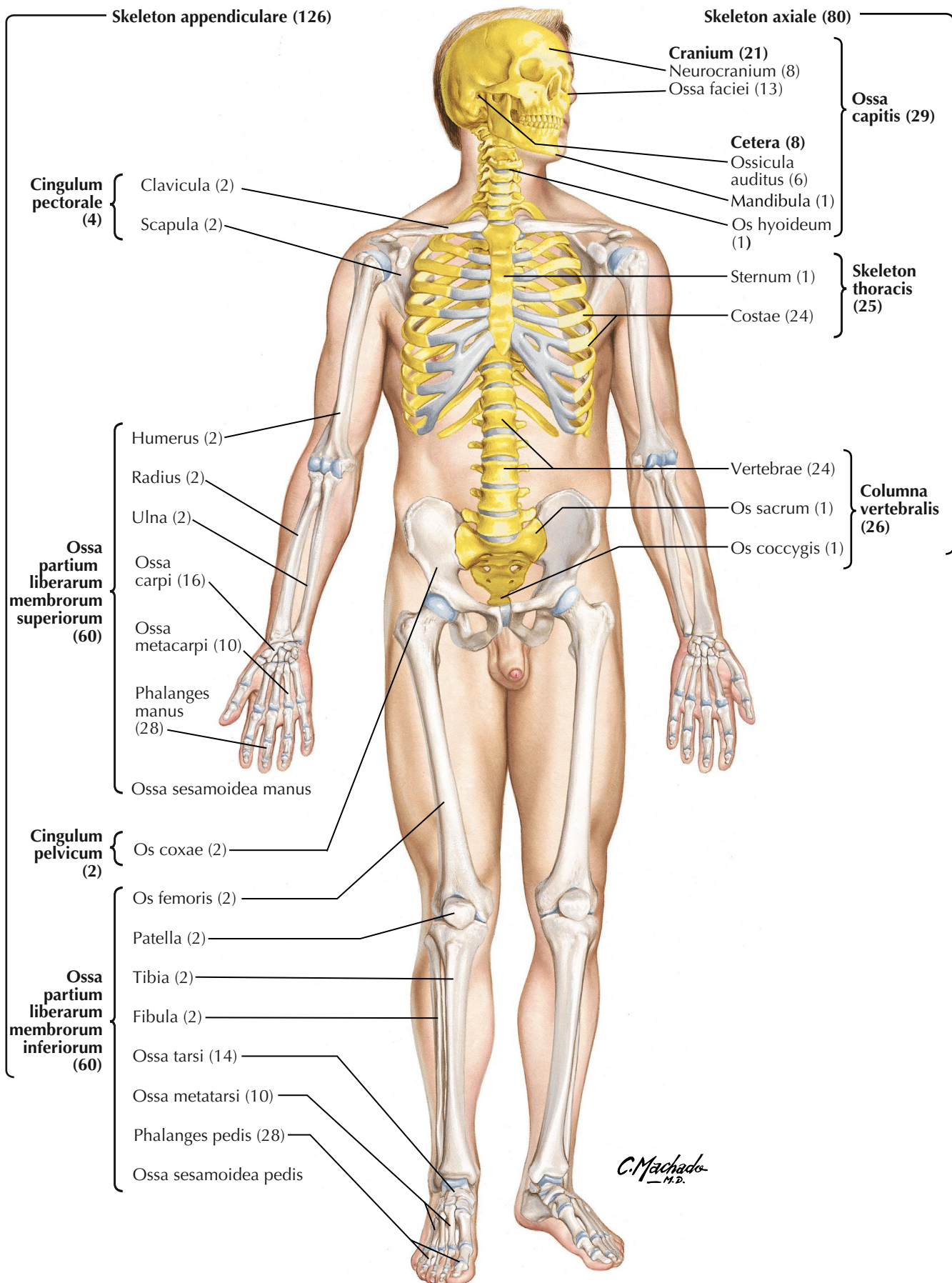

## Structure of Juncturae synoviales



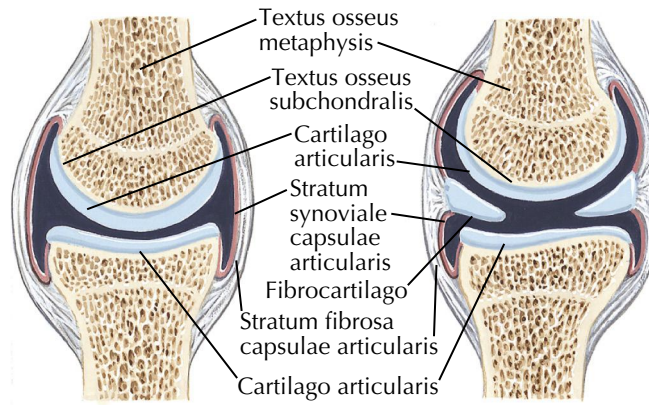

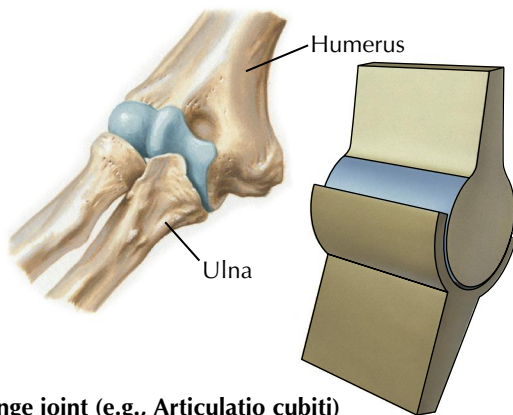

A. Hinge joint (e.g., Articulatio cubiti)



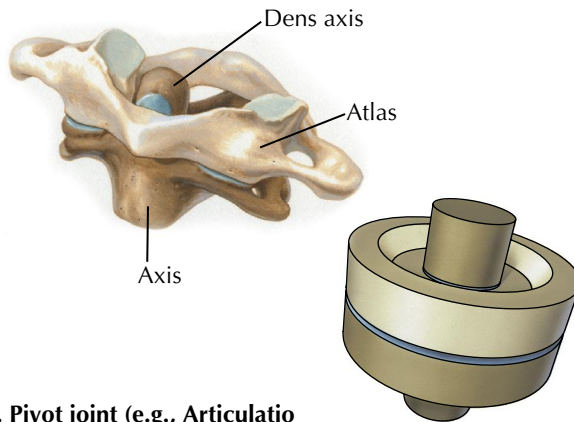

B. Pivot joint (e.g., Articulatio atlantoaxialis mediana)



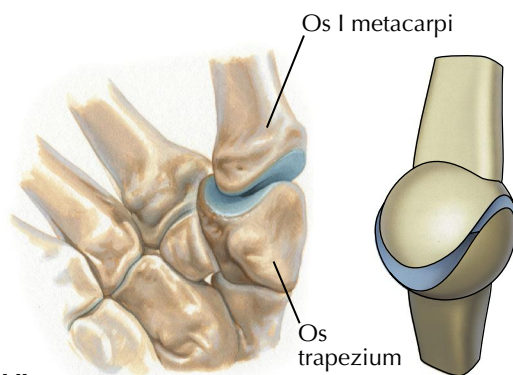

C. Saddle joint (e.g., Articulatio carpometacarpea pollicis)



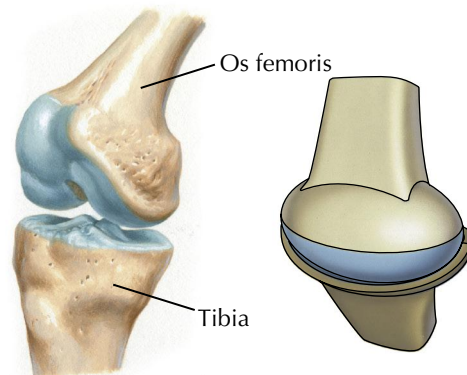

D. Condyloid joint (e.g., Articulatio genus)



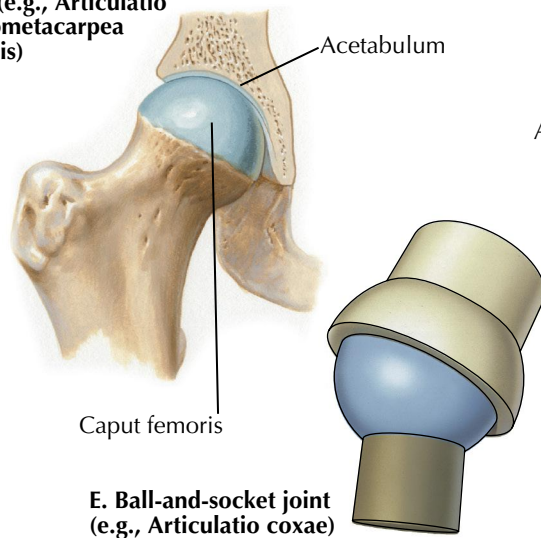

E. Ball-and-socket joint (e.g., Articulatio coxae)



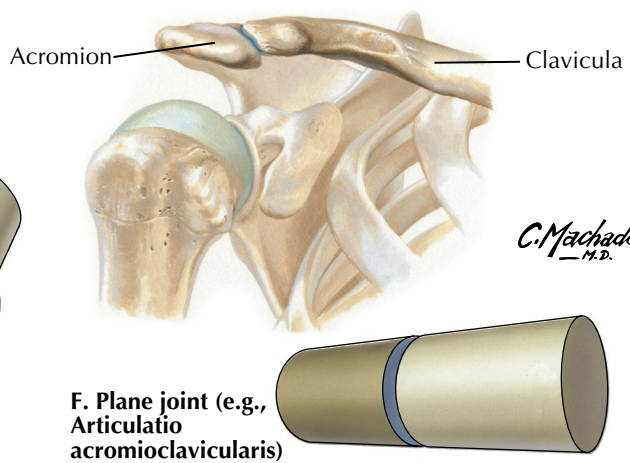

F. Plane joint (e.g., Articulatio acromioclavicularis)

C. Machado  
— M.D.

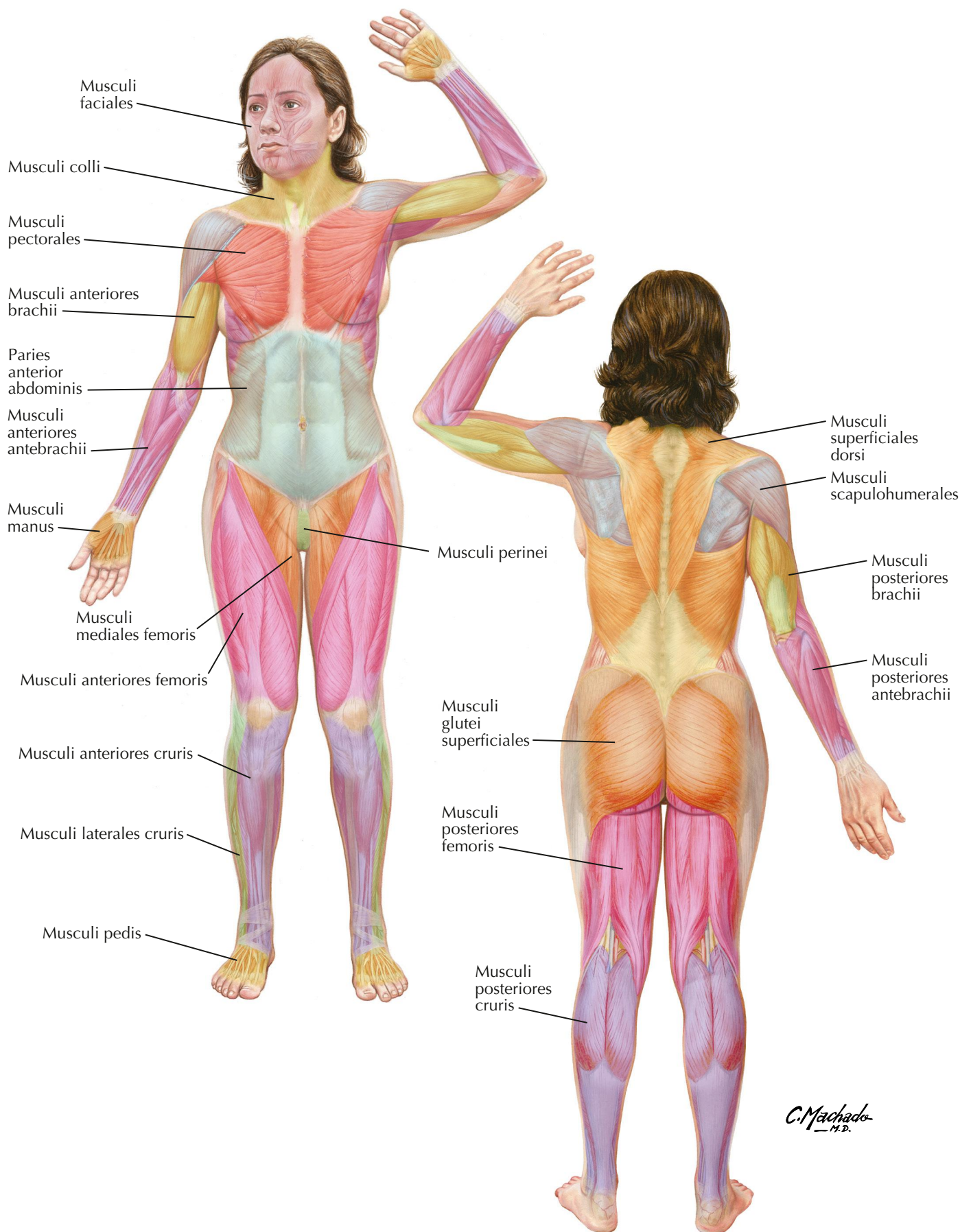

### Segmental innervation of upper limb movements



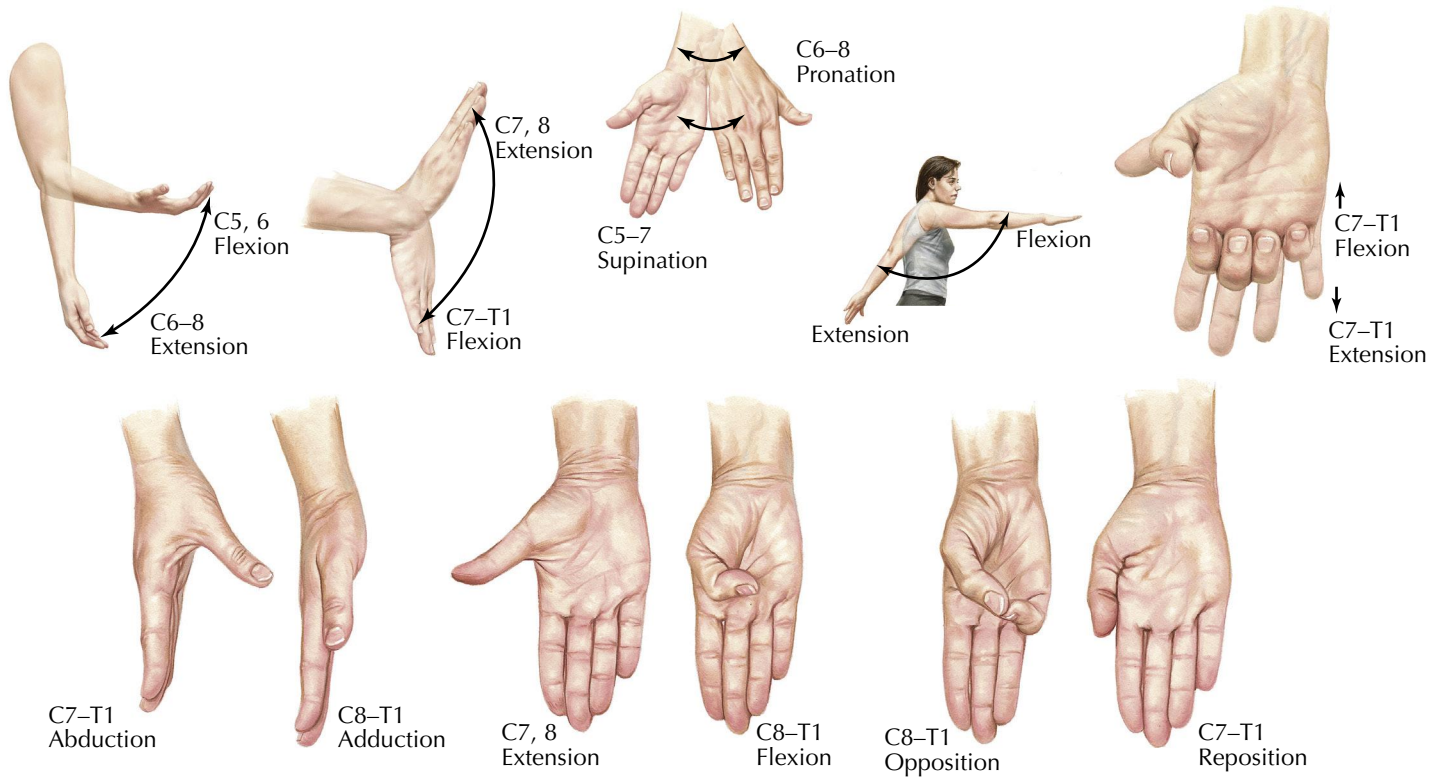

### Segmental innervation of lower limb movements

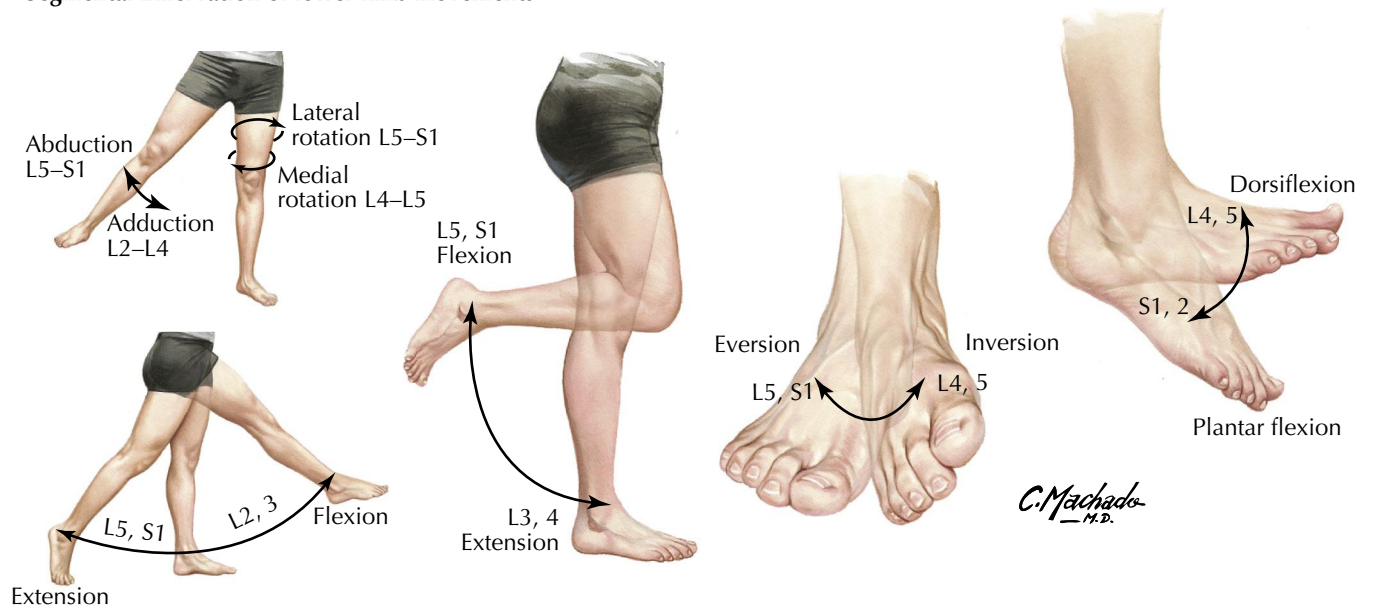

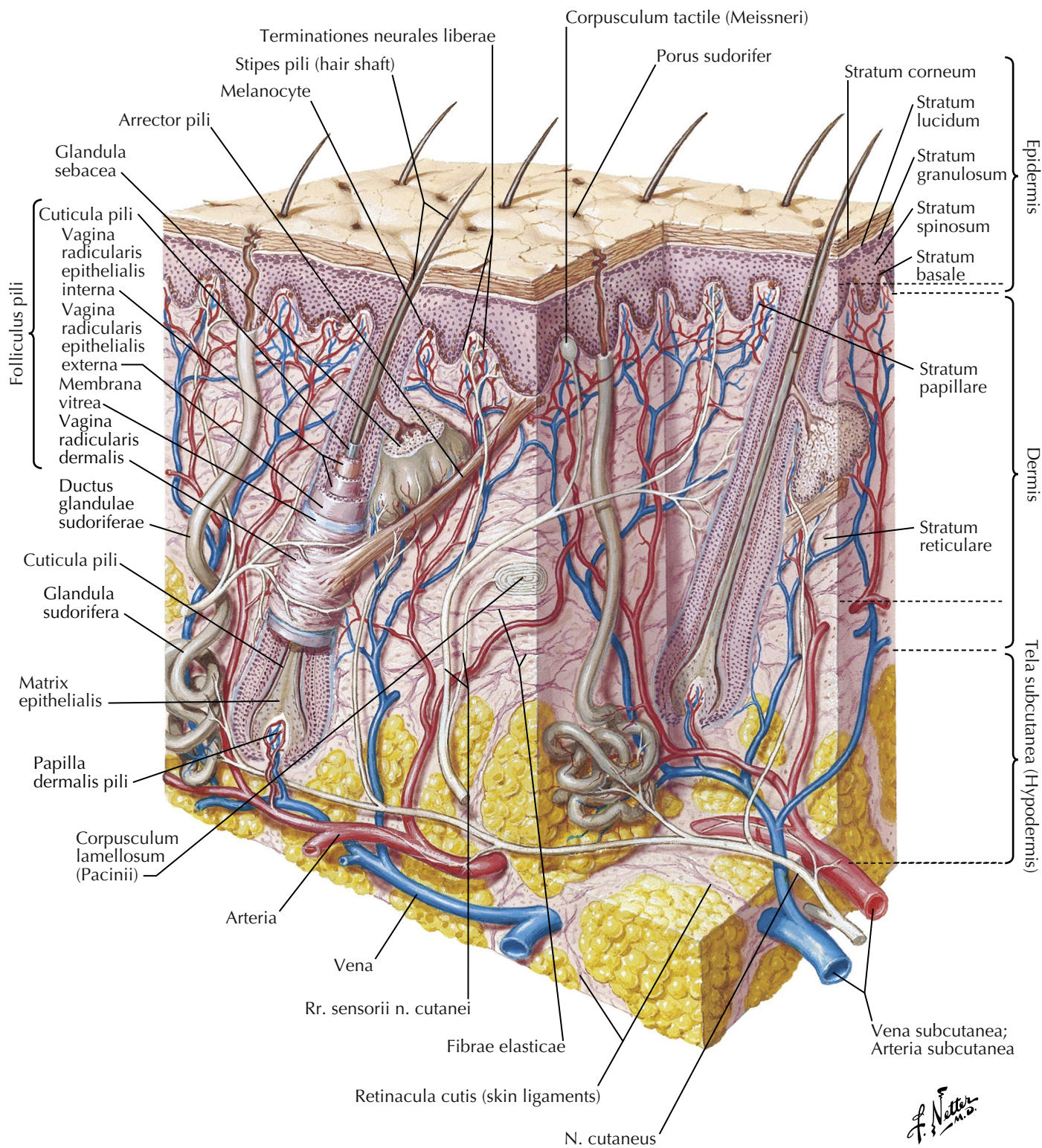

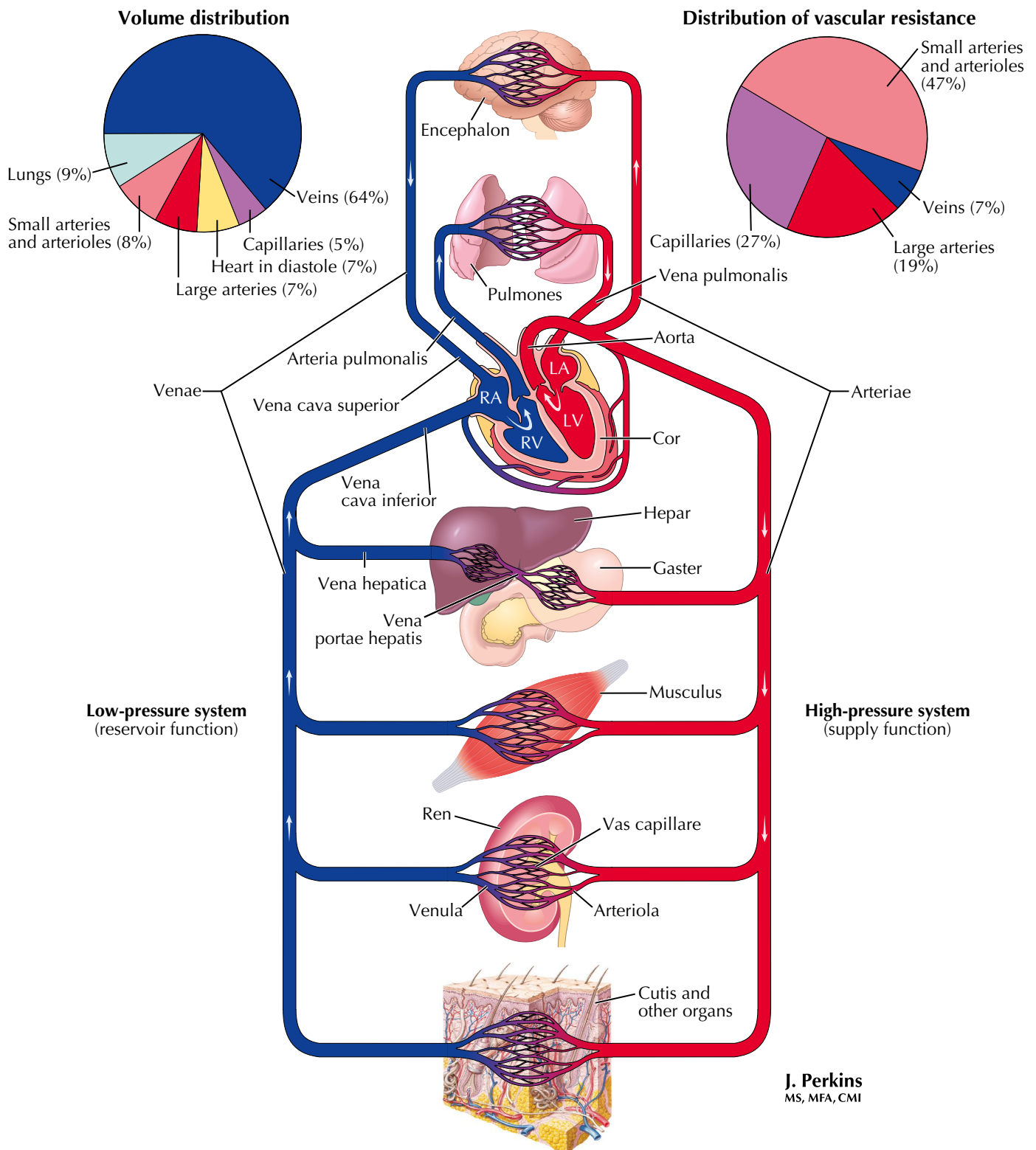

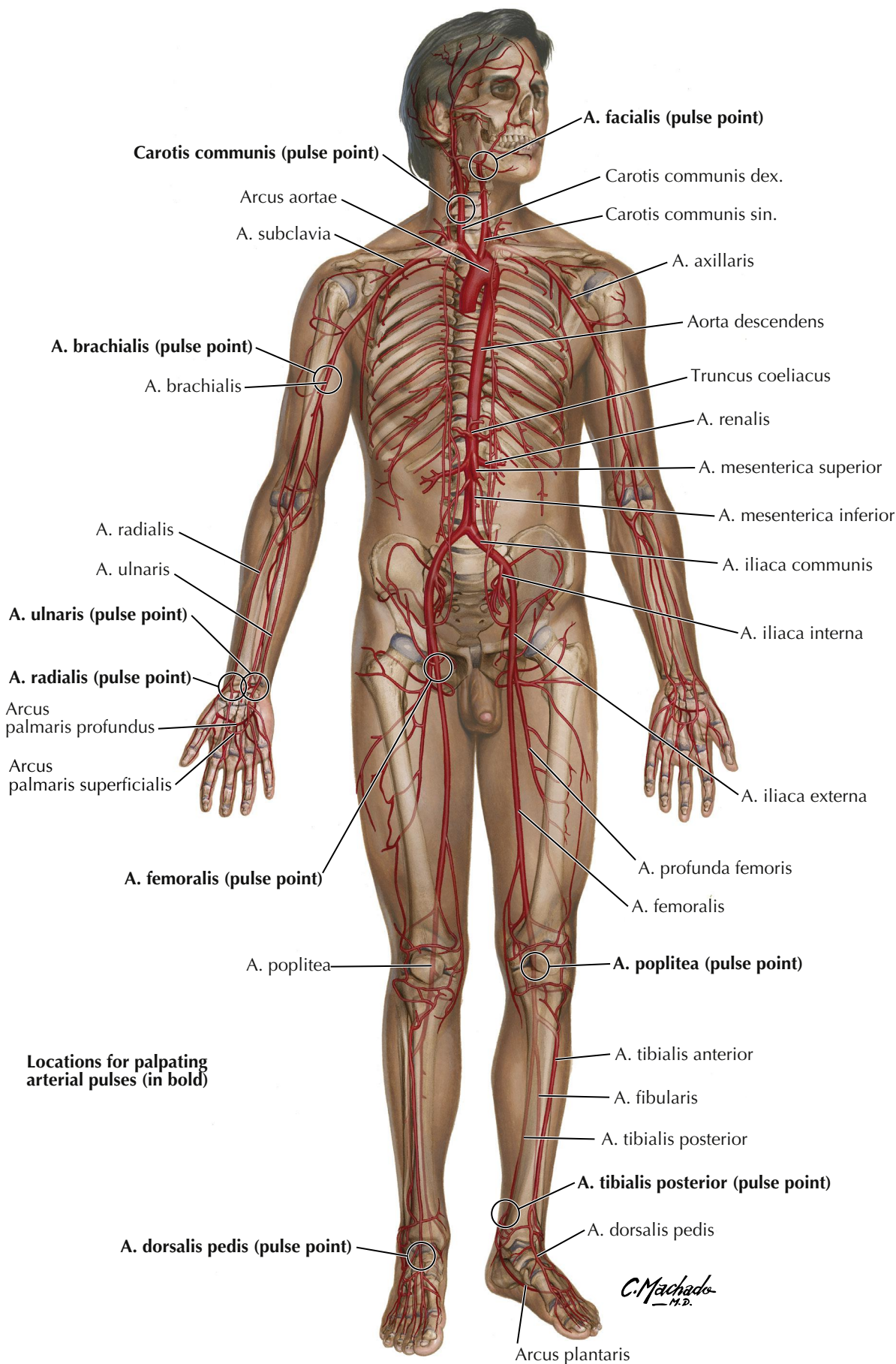

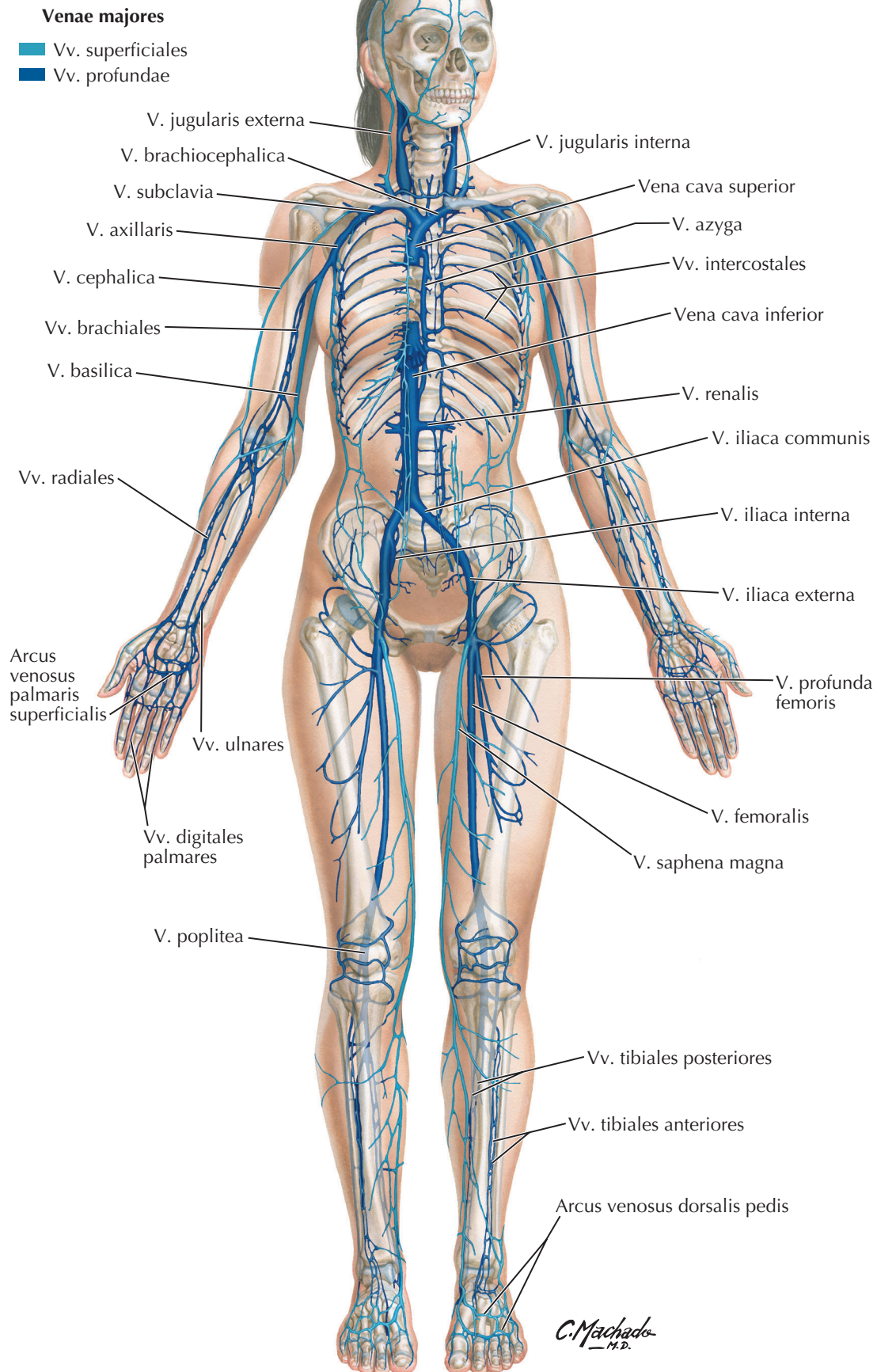

# Vasa Lymphatica and Organa Lymphoidea: Overview

